



عافر قسمك يستاهل 

العملي
في
  الحيوان

By : Ahmed Salah 

☆ Connective tissue Proper :

- Reticular connective tissue:

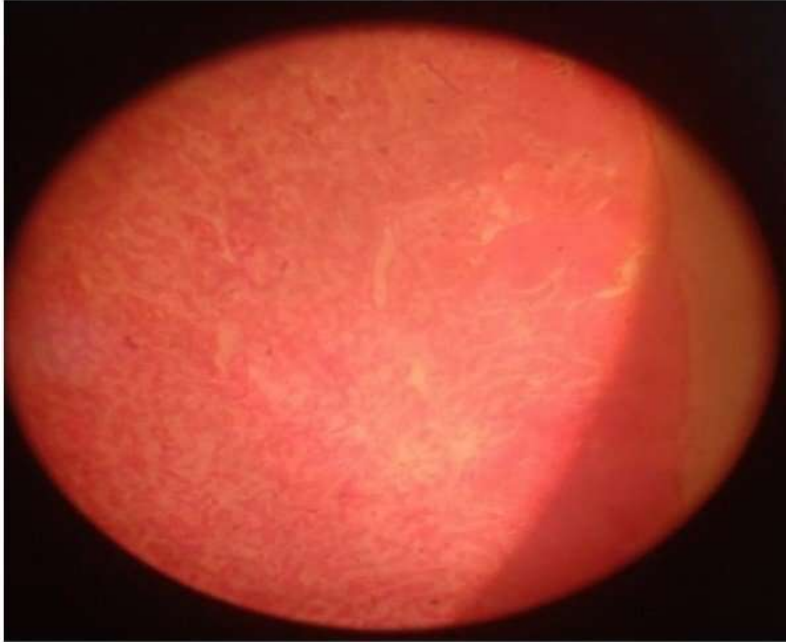

■ دي العينة يا دكترة اللي هتشوفها تحت الميكروسكوب .

■ طب تعالى بقى نشوف الرسمة اللي هترسمها بنفسك .

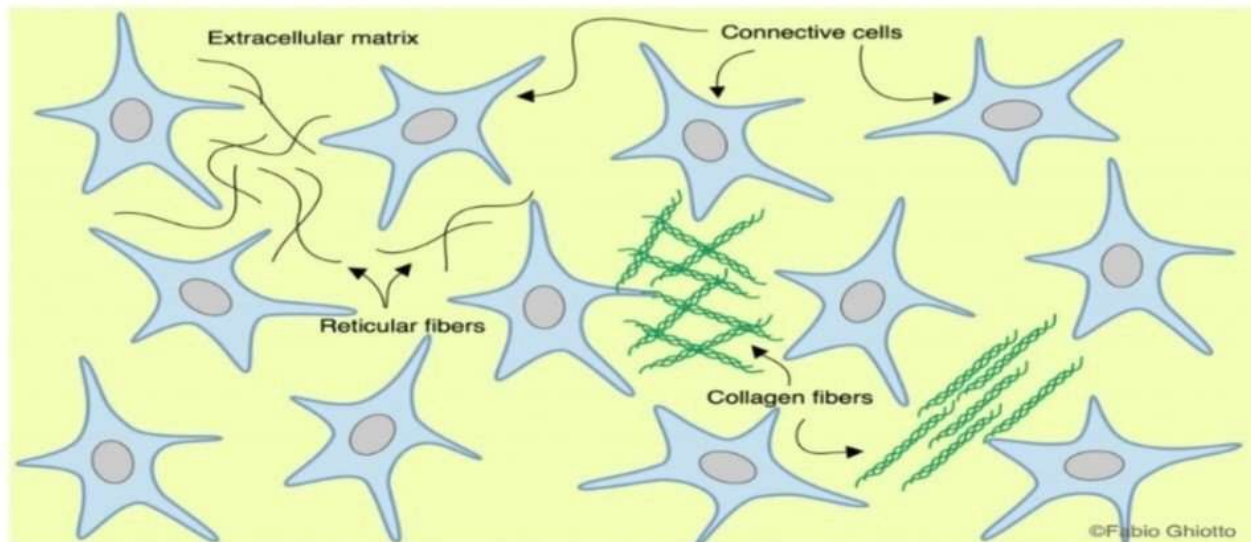

- Fibrous connective tissue:

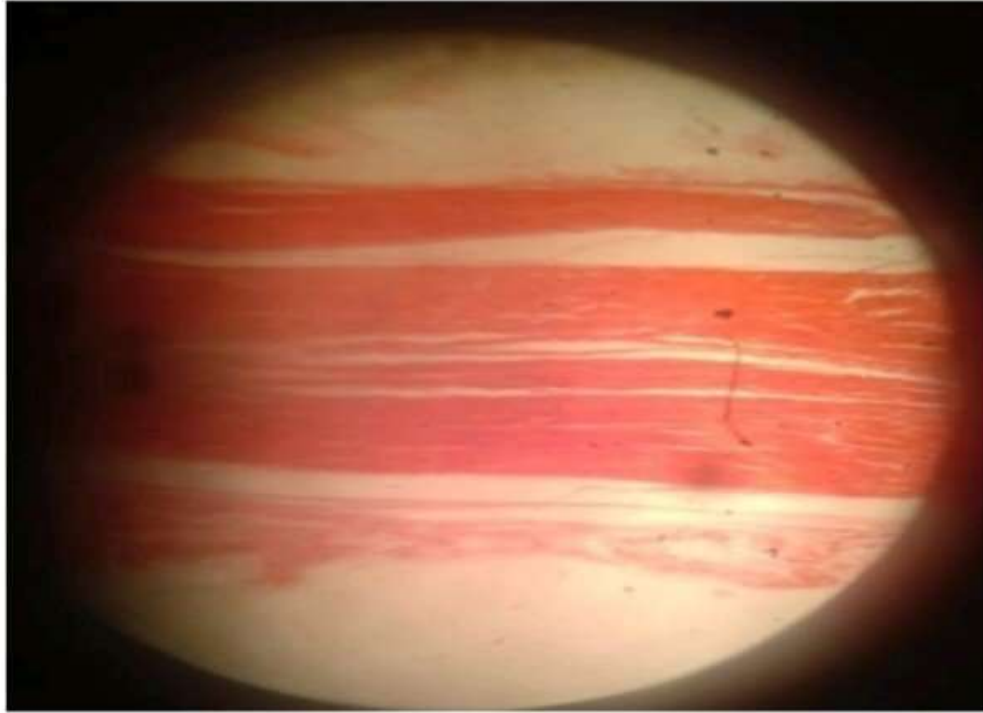

■ دي العينة اللي هتشوفها تحت الميكروسكوب .

■ طب تعالى بقى نشوف الرسمة :

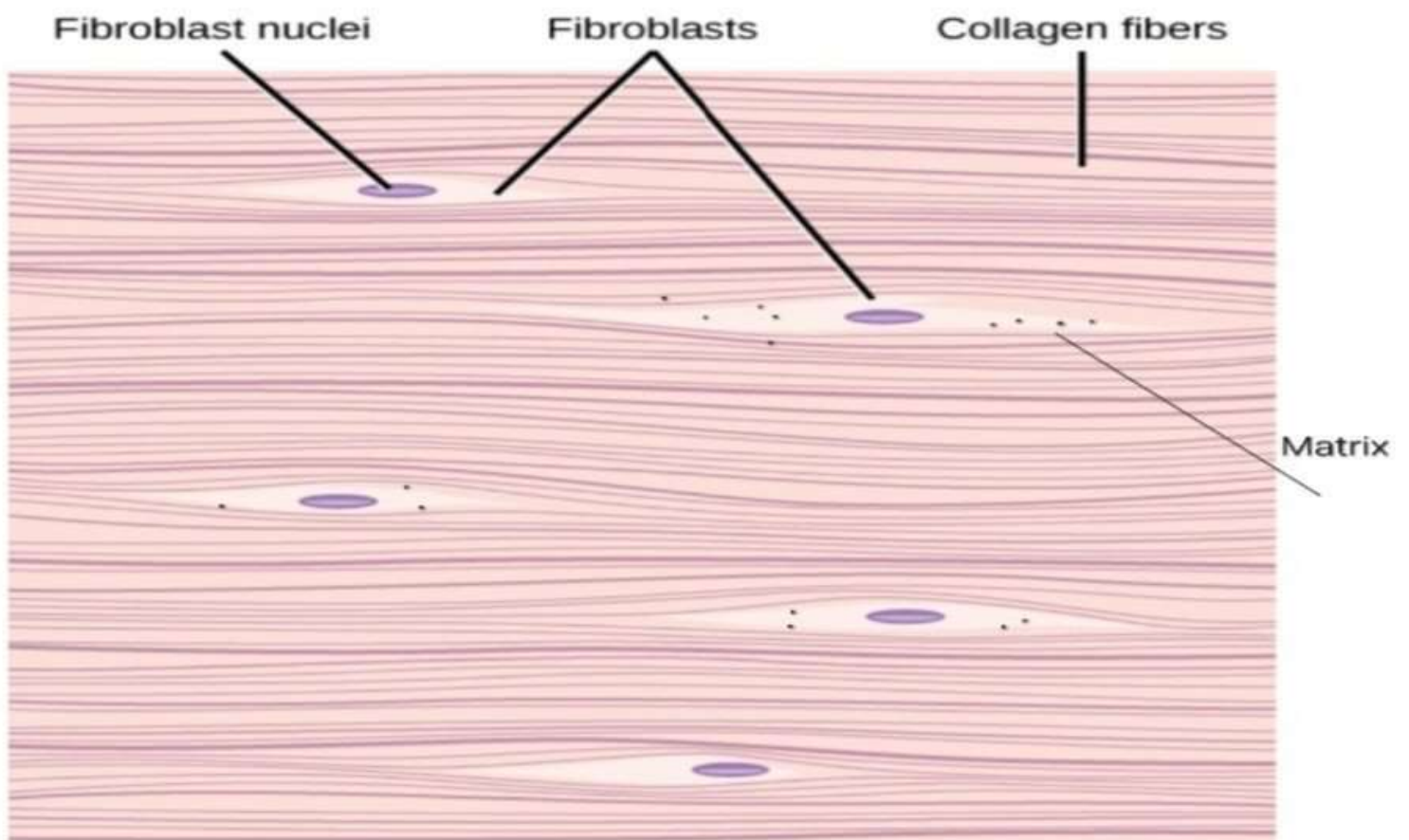

- Mucous connective tissue:

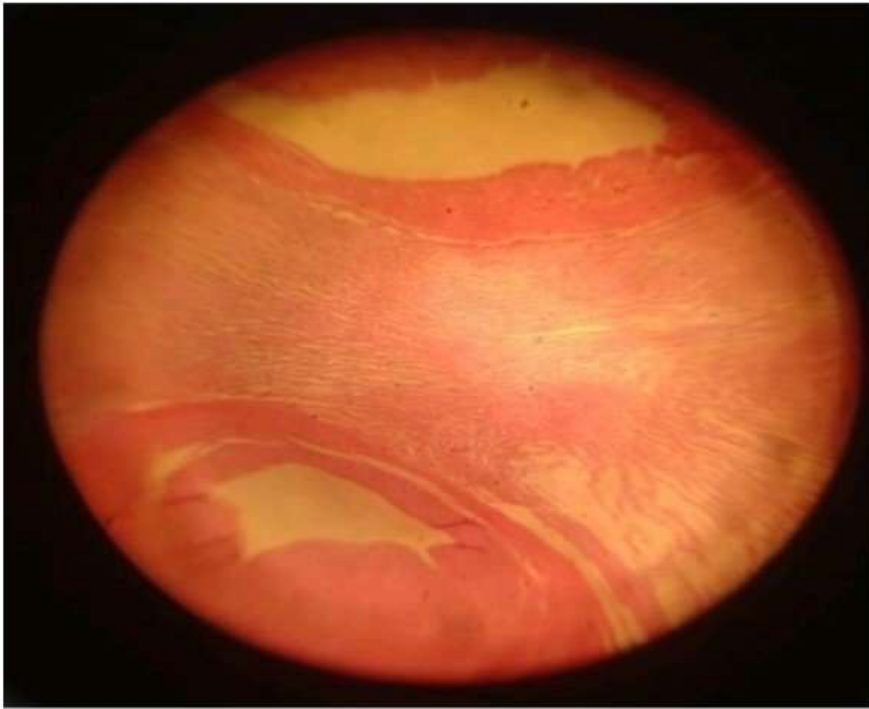

■ دي العينة اللي هتشوفها تحت الميكروسكوب .

■ طب تعالى بقى نشوف الرسمة :



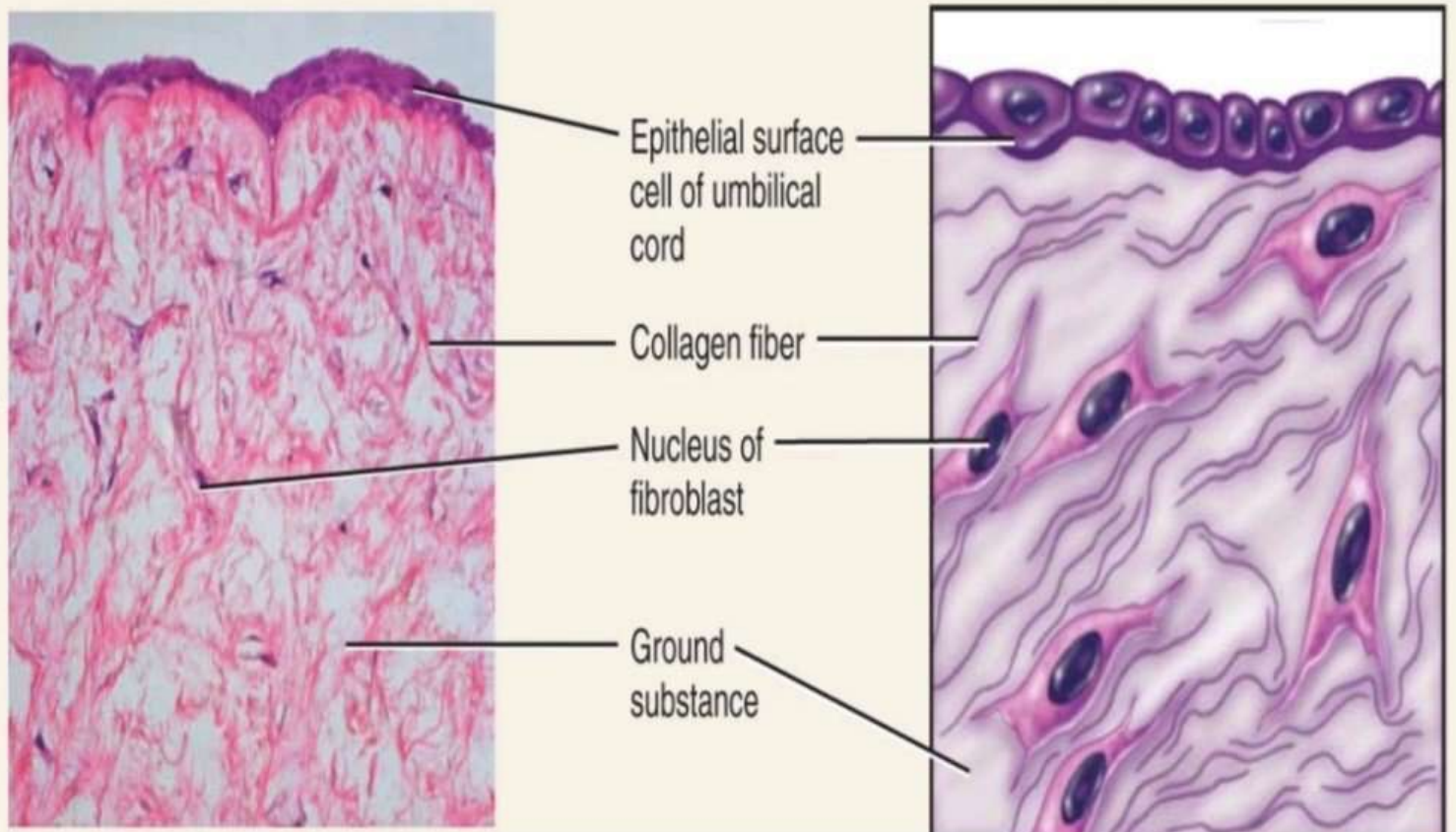

- Areolar connective tissue :



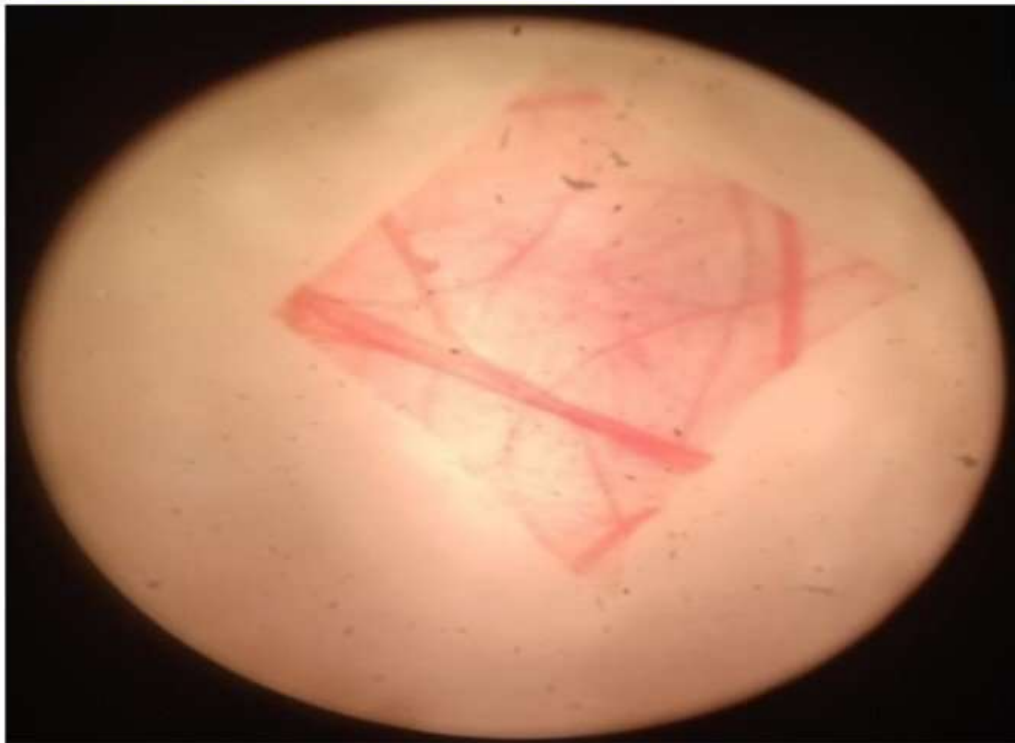

■ طب تعالى بقى نشوف الرسمة:



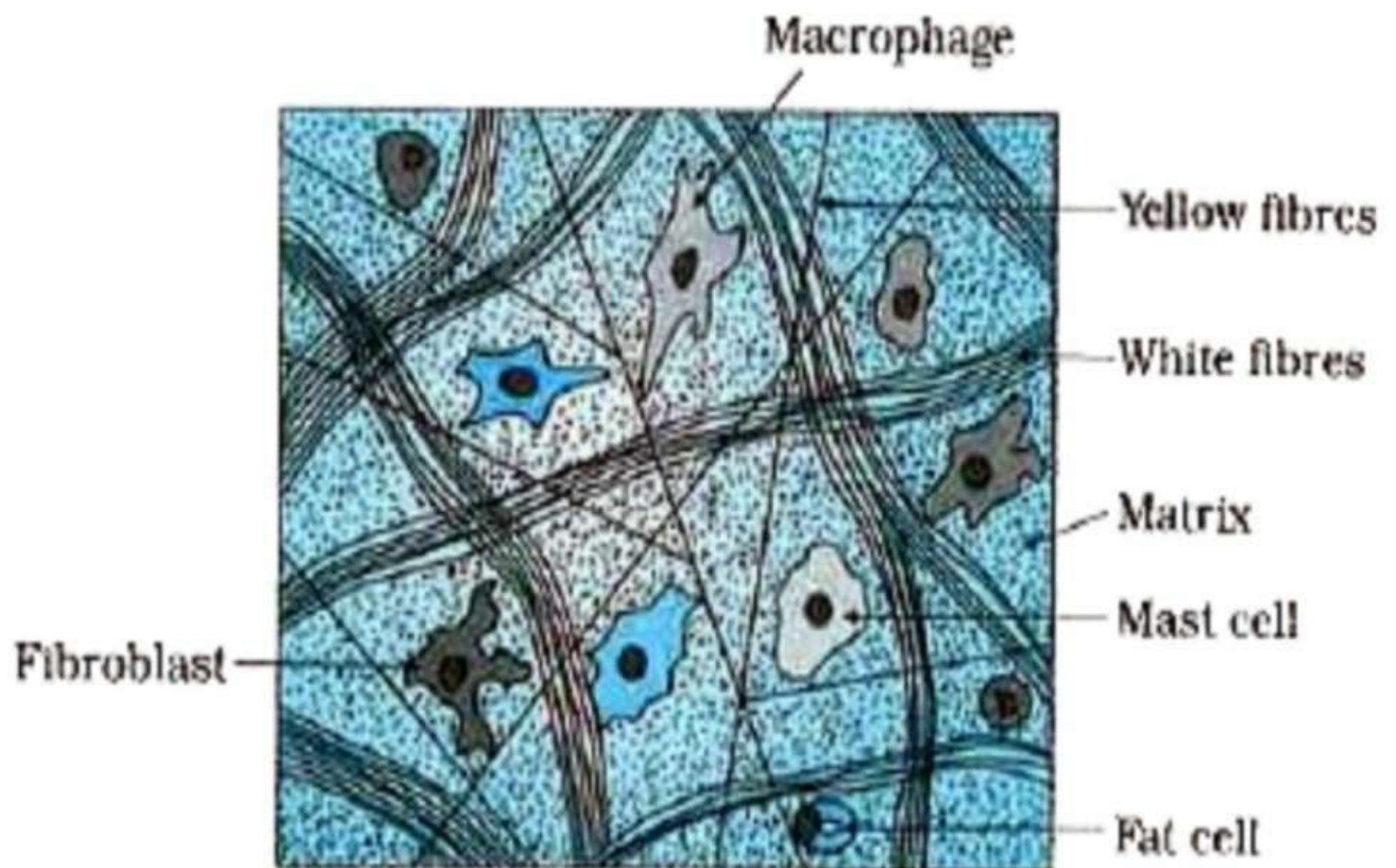

- Adipose connective tissue:



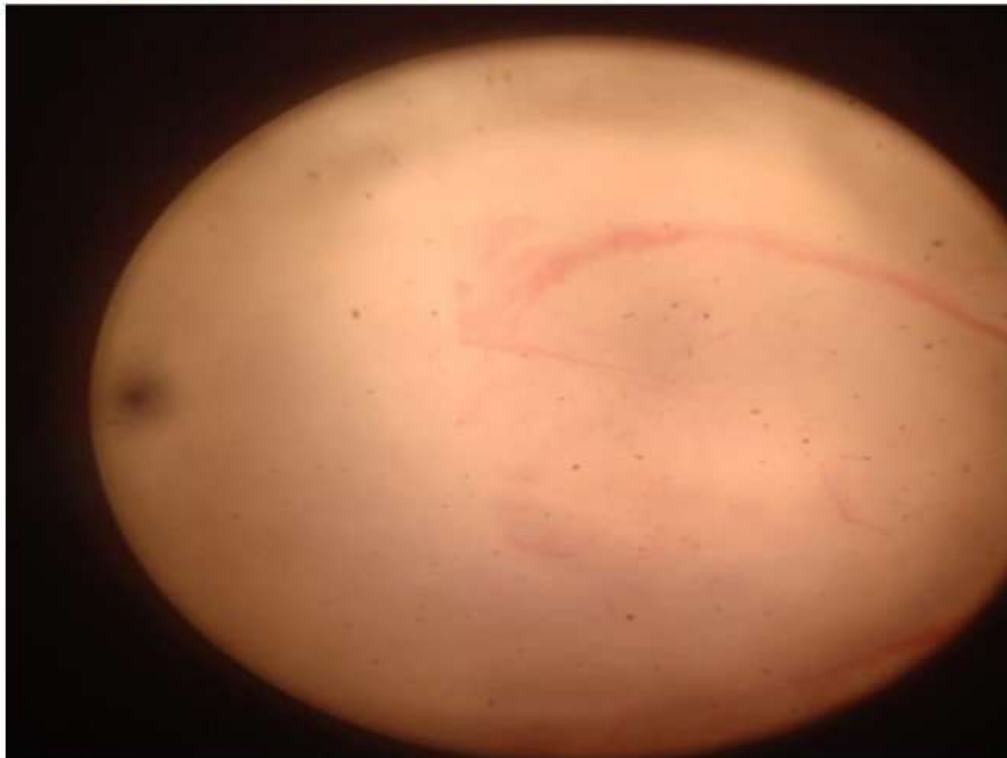

■ طب تعالى نشوف الرسمة:



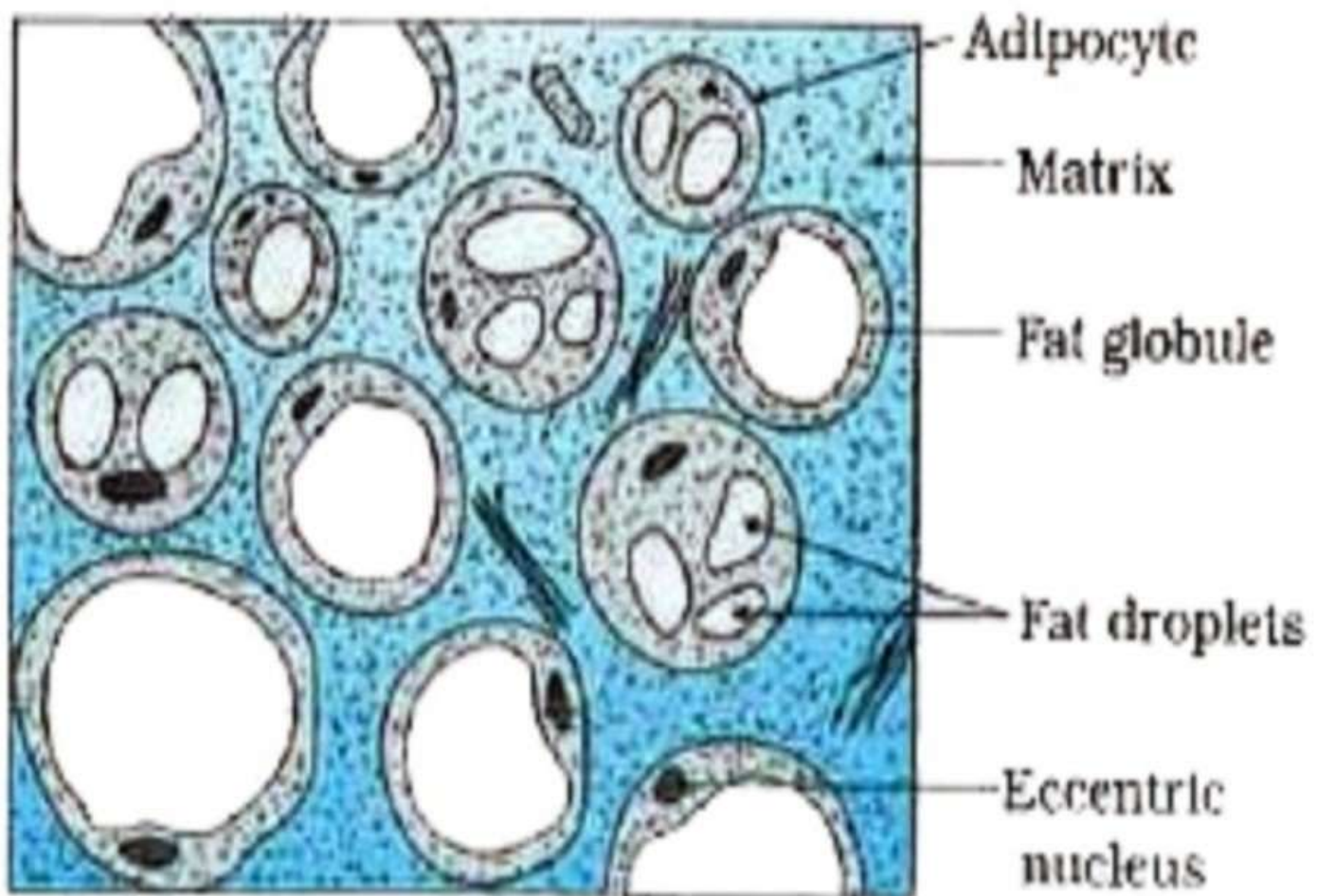

- Elastic connective tissue:

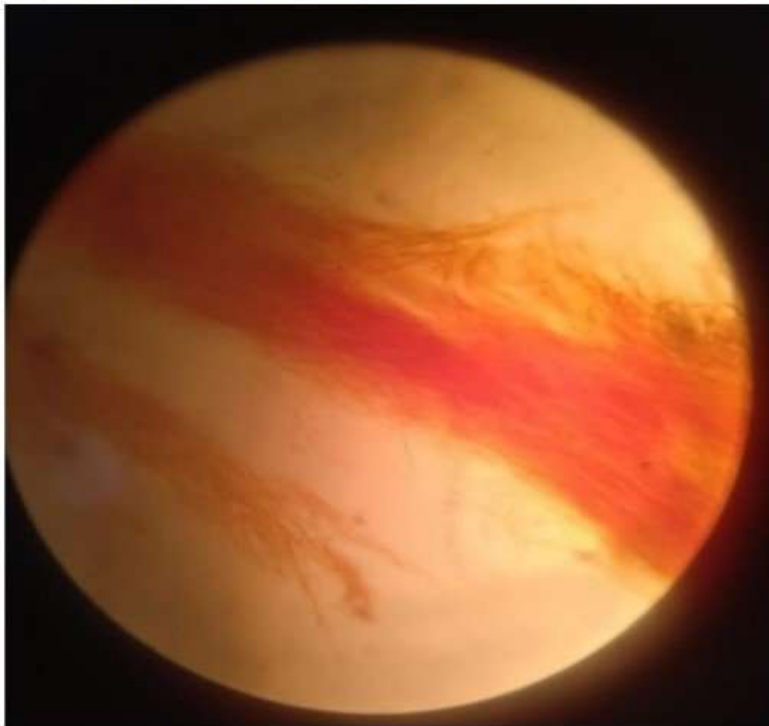

■ طب تعالى بقى نشوف الرسمة:



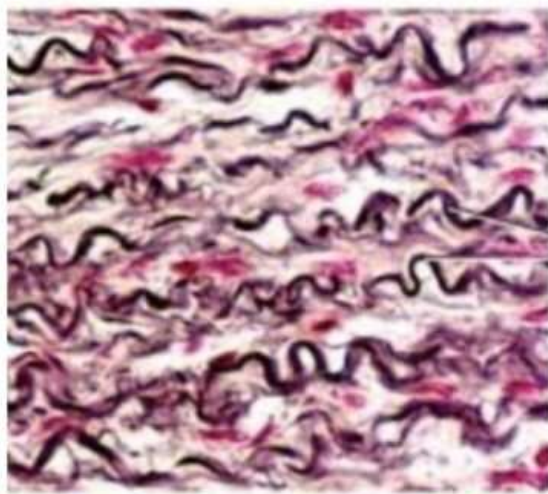

Nucleus of fibroblast

Elastic lamellae (sheets of elastic material)



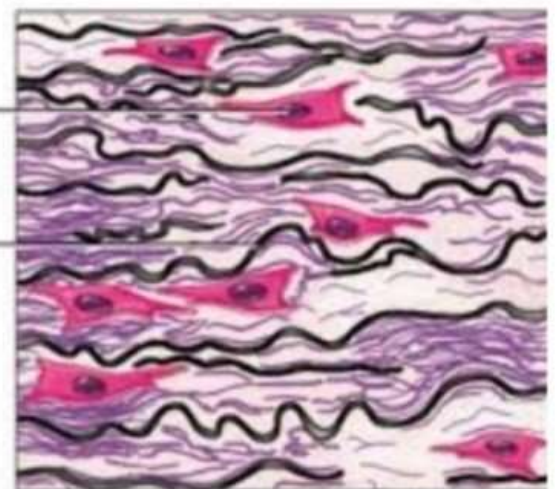

Elastic

Elastic fiber



☆ Skeletal connective tissue:

● Hyaline cartilage:



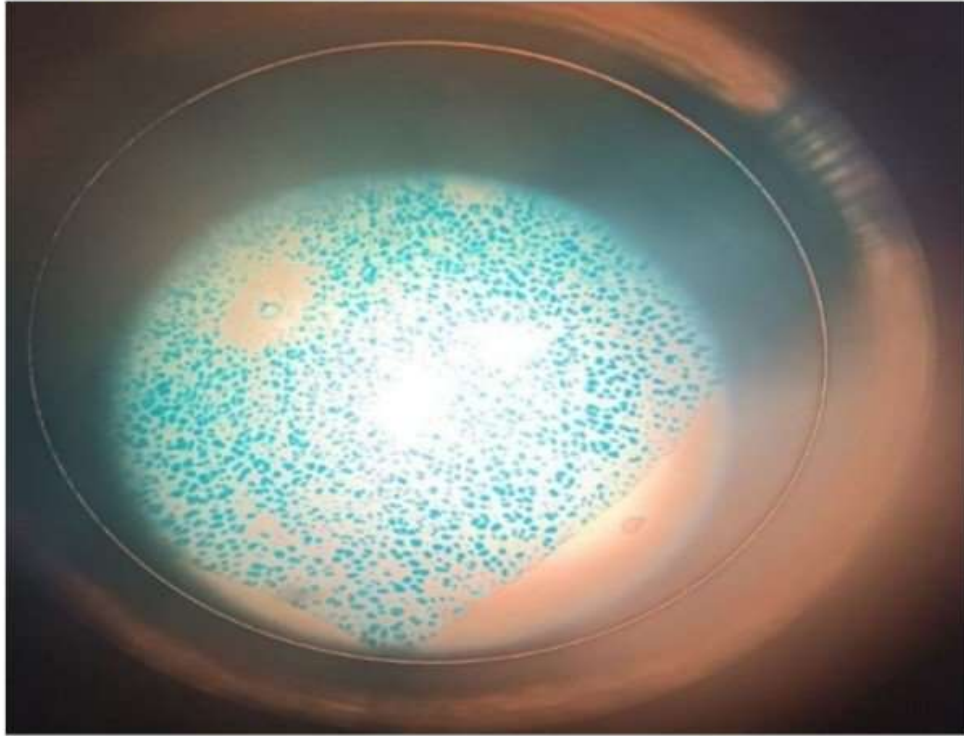

■ طب تعالى بقى نشوف الرسمة:



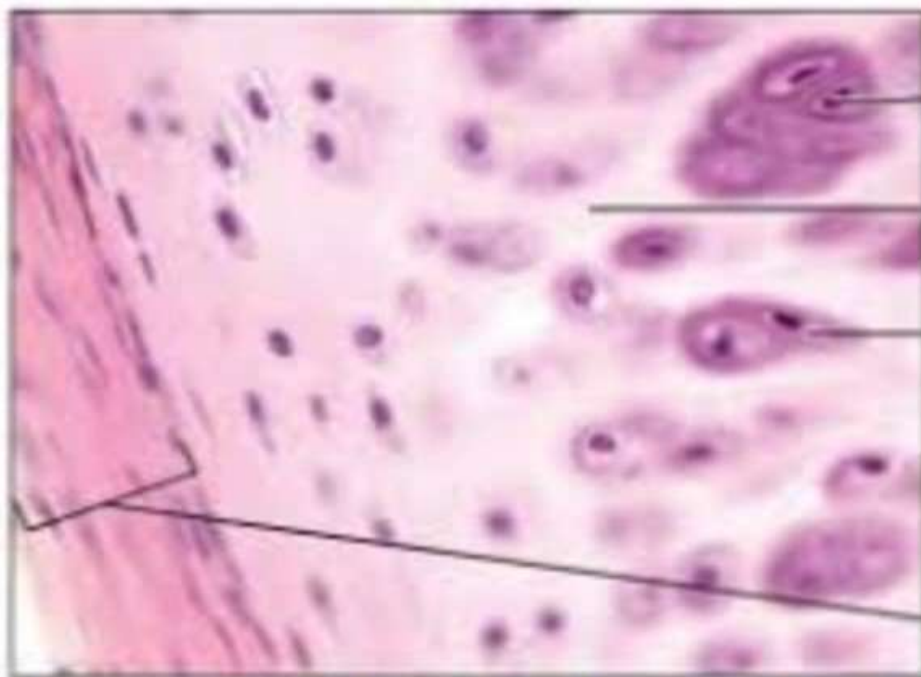

Chondrocyte
in a lacuna

Matrix

Lacuna

Perichondrium

• Dense Bone :

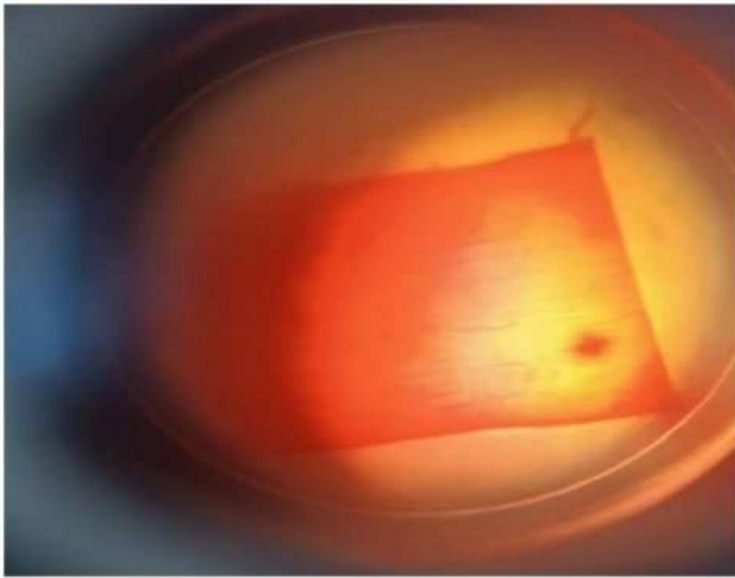

L.S



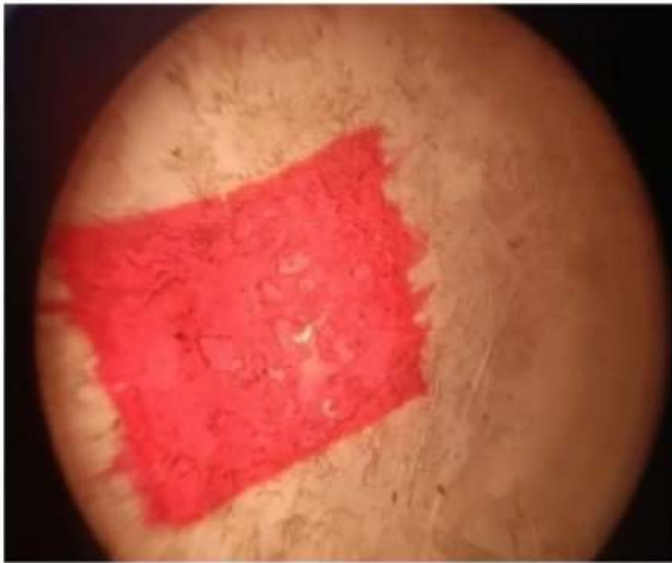

T.S

■ طب تعالى بقى نشوف الرسمة:

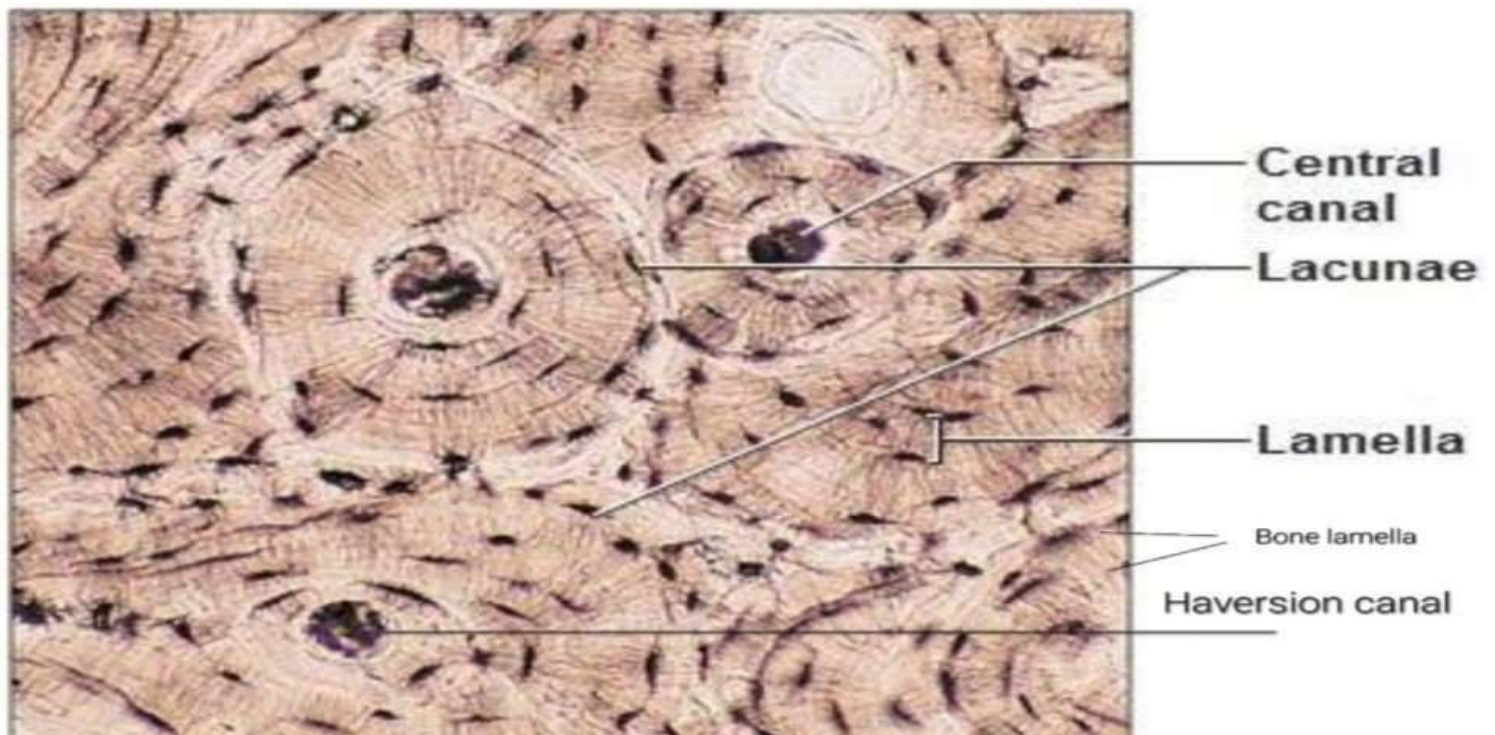

☆ Smooth Muscle :



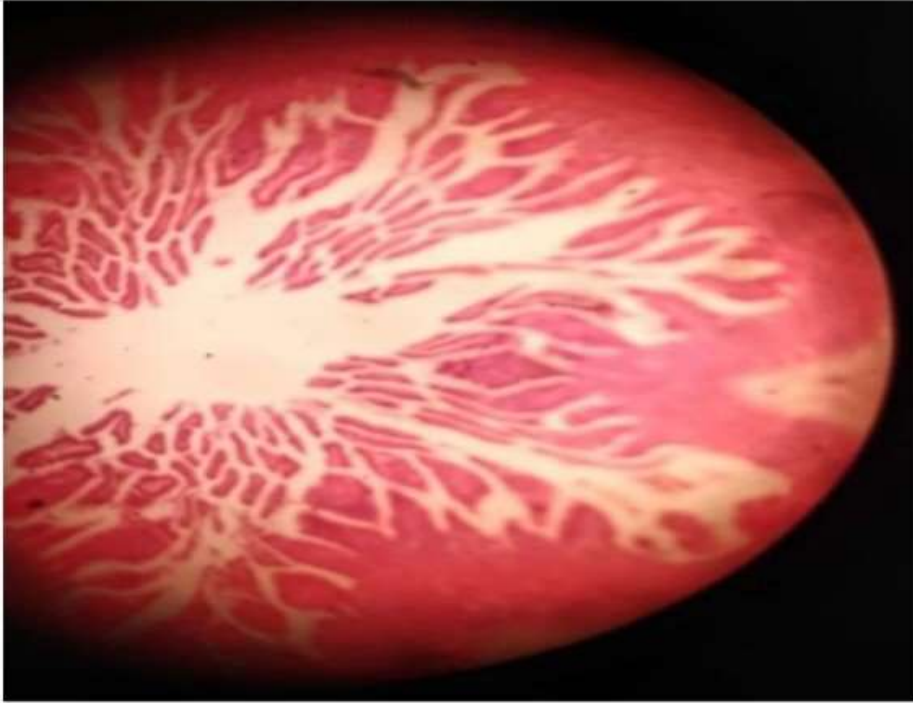

● طب تعالى بقى نشوف الرسمة :

**Smooth
muscle**



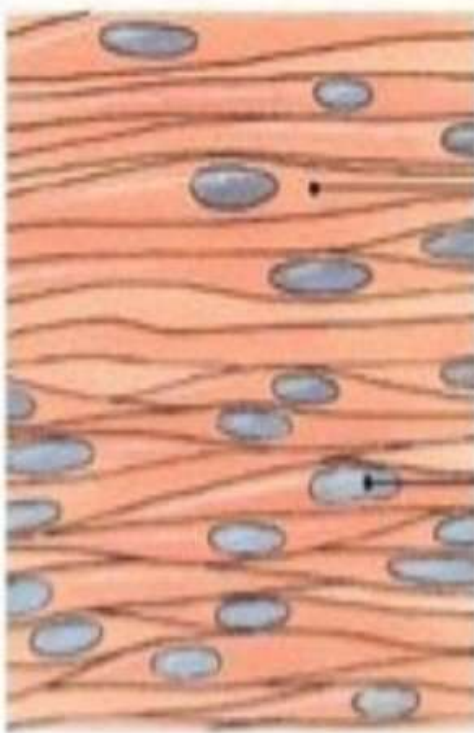

Muscle fiber

Nucleus

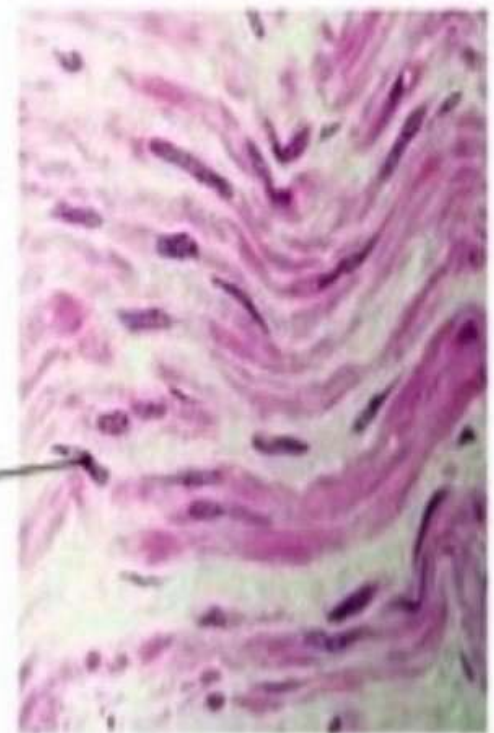

☆ Vascular connective tissue:

• Film of Human blood :

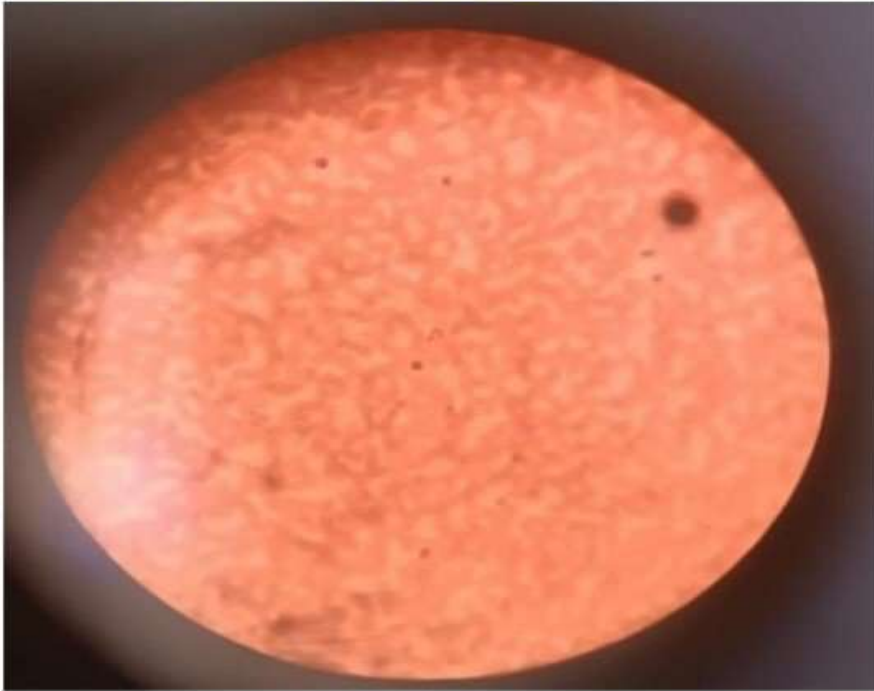

■ طب تعالى بقى نشوف الرسمة:



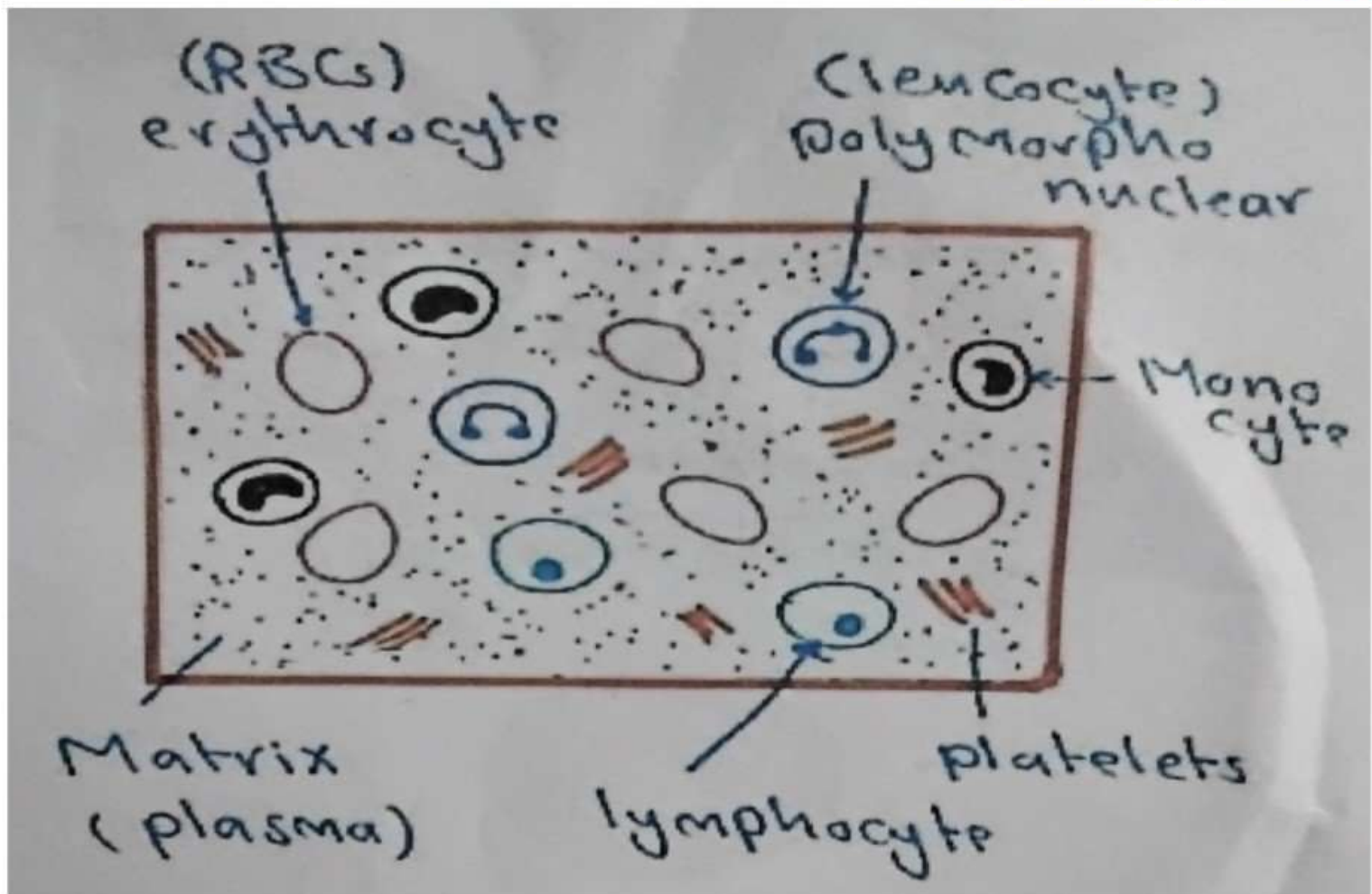

☆ Muscular tissue:

● Unstrained muscle fibres :



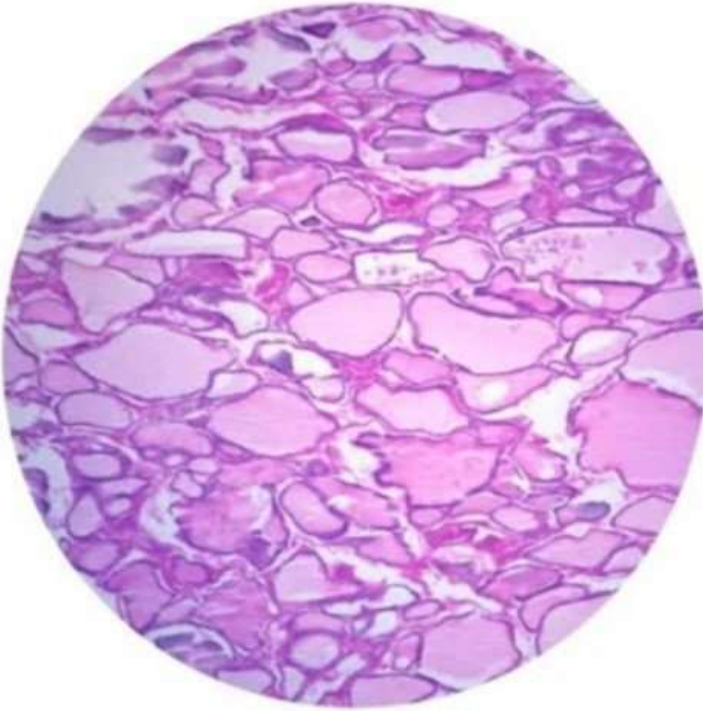

■ طب تعالى بقى نشوف الرسمة :

Myofibers



Matrix

- Straited muscles :



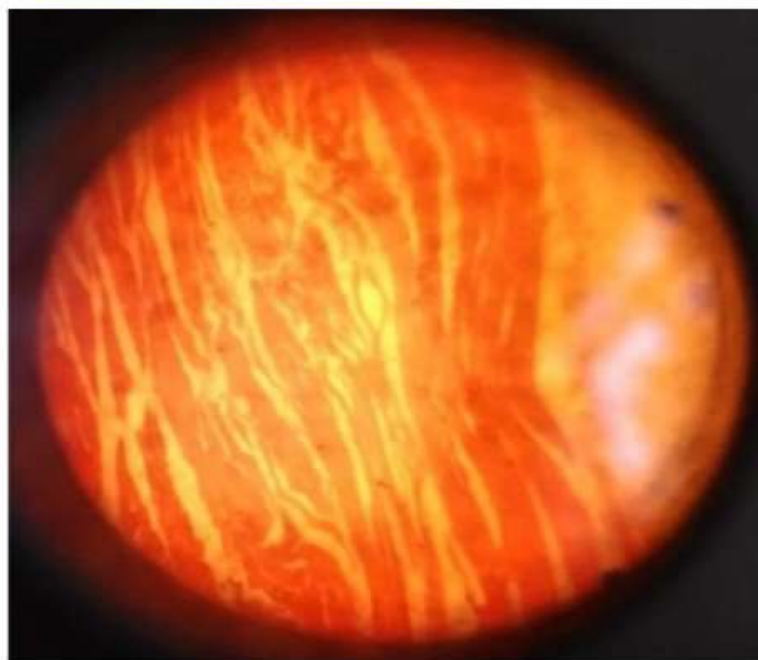

■ طب تعالى بقى نشوف الرسمة :



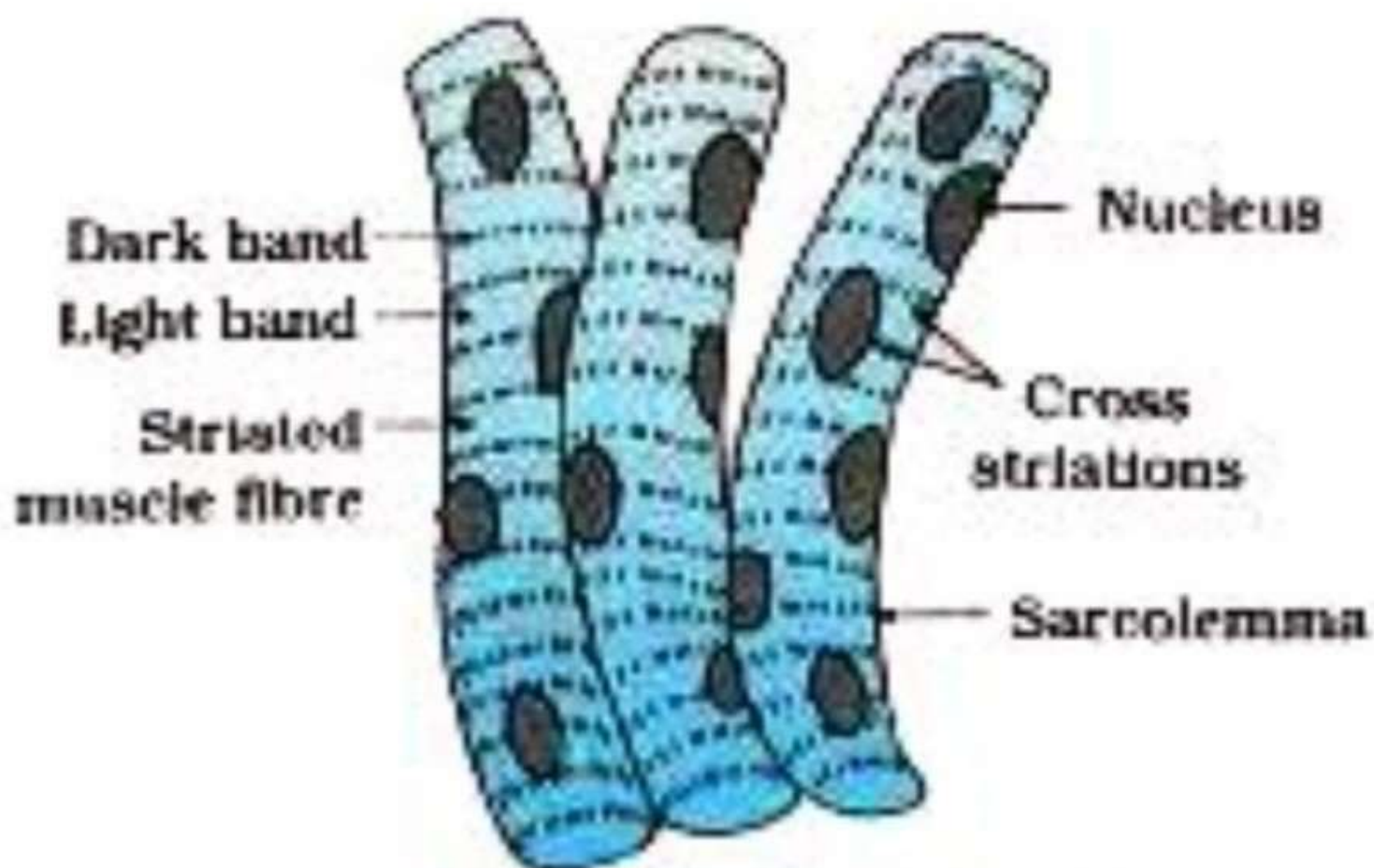

- Cardiac muscle:



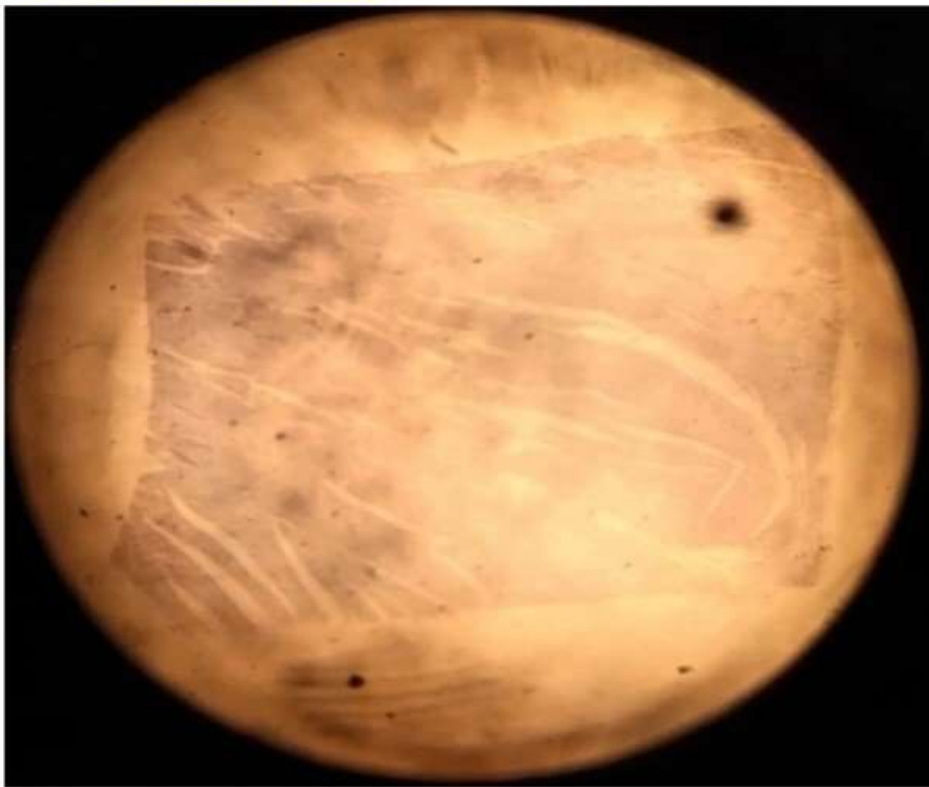

■ طب تعالى بقى نشوف الرسمة:

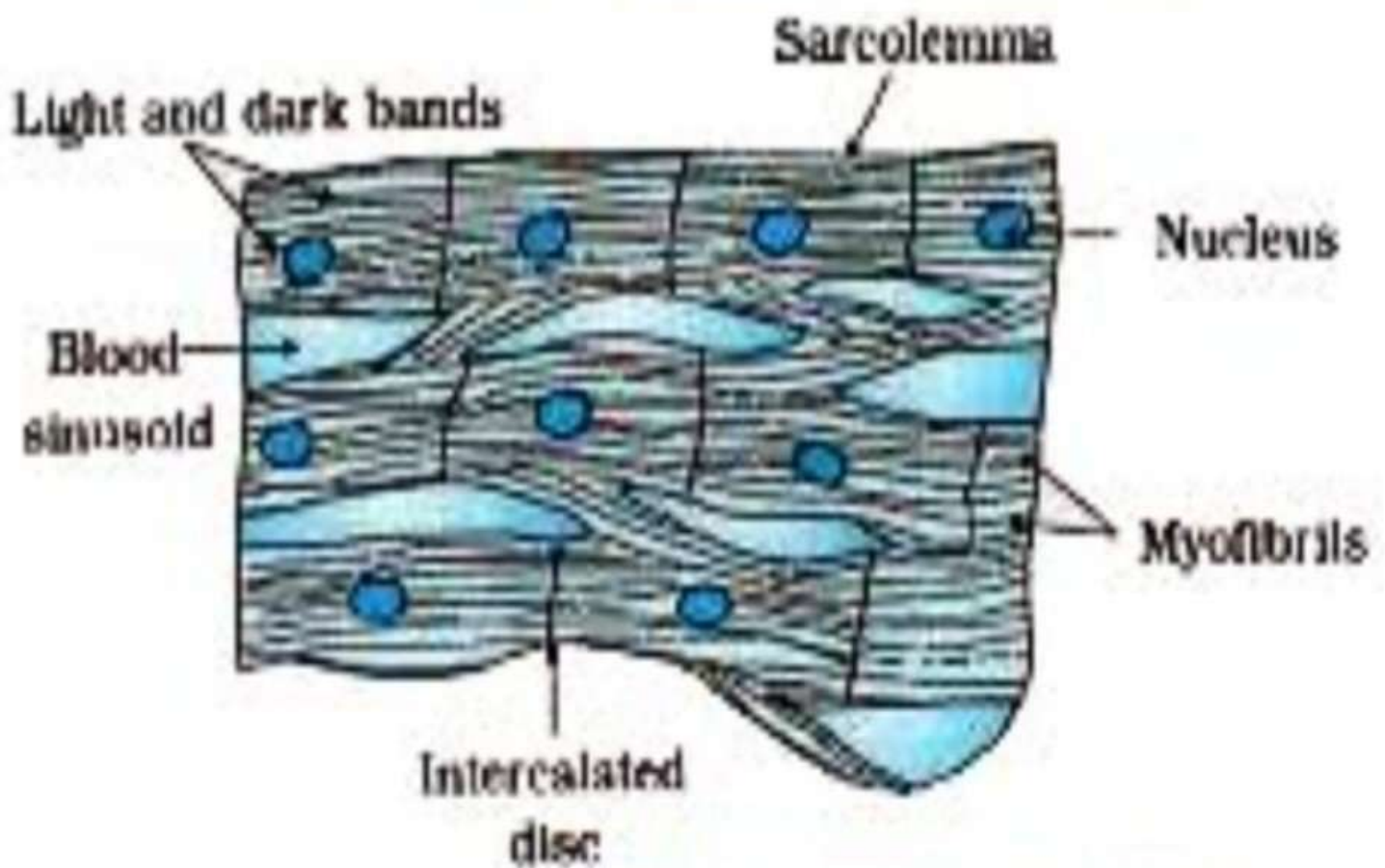

☆ Nervous system:

● T.s in sciatic nerve of cat :

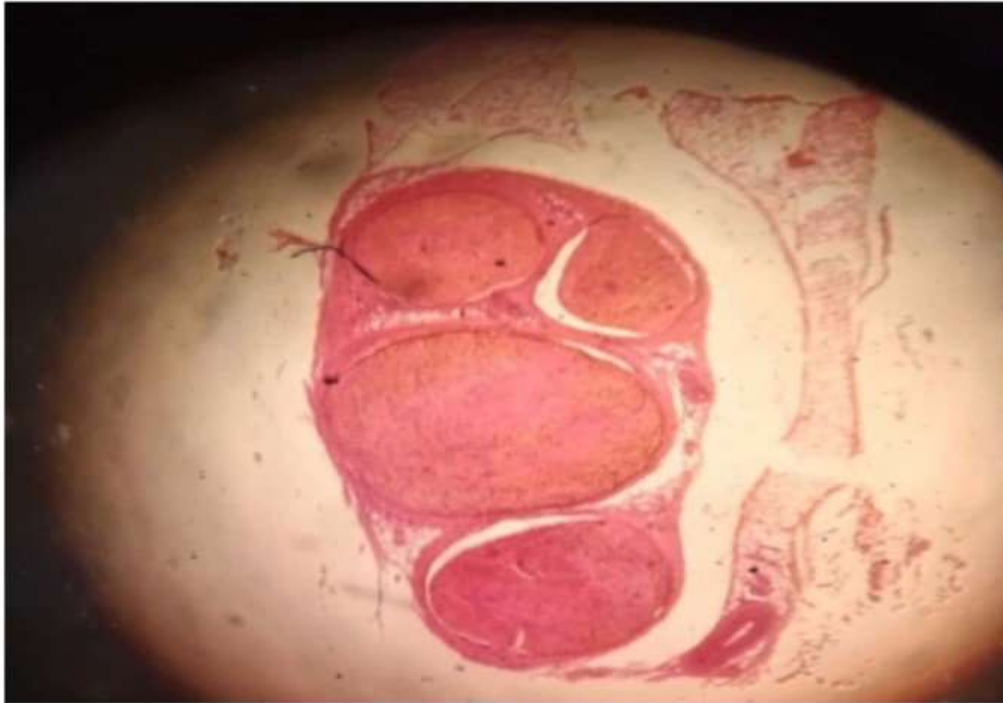

■ طب تعالى بقى نشوف الرسمة :

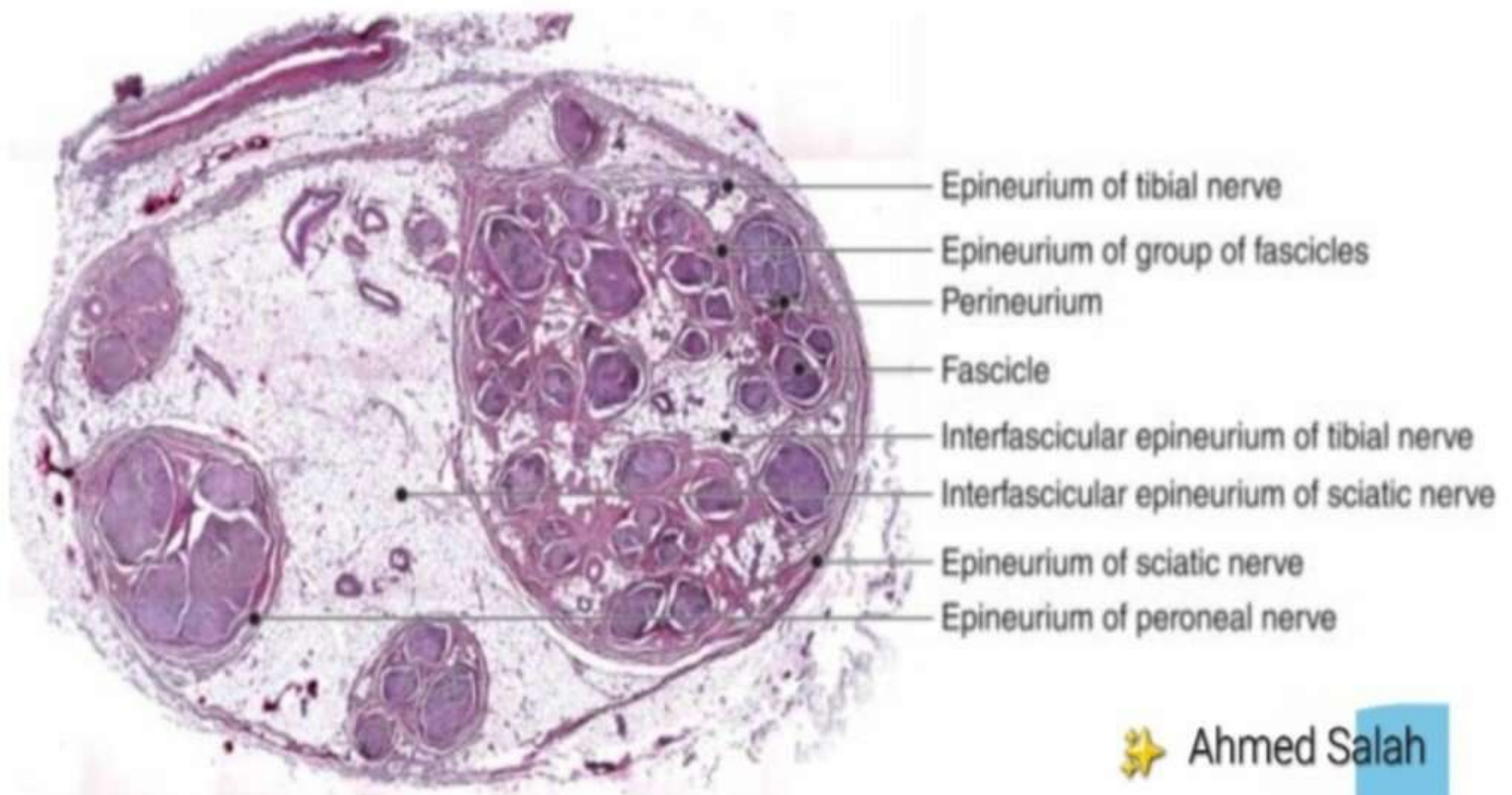

✨ Ahmed Salah

• T.s of Spinal cord of the Rabbit :

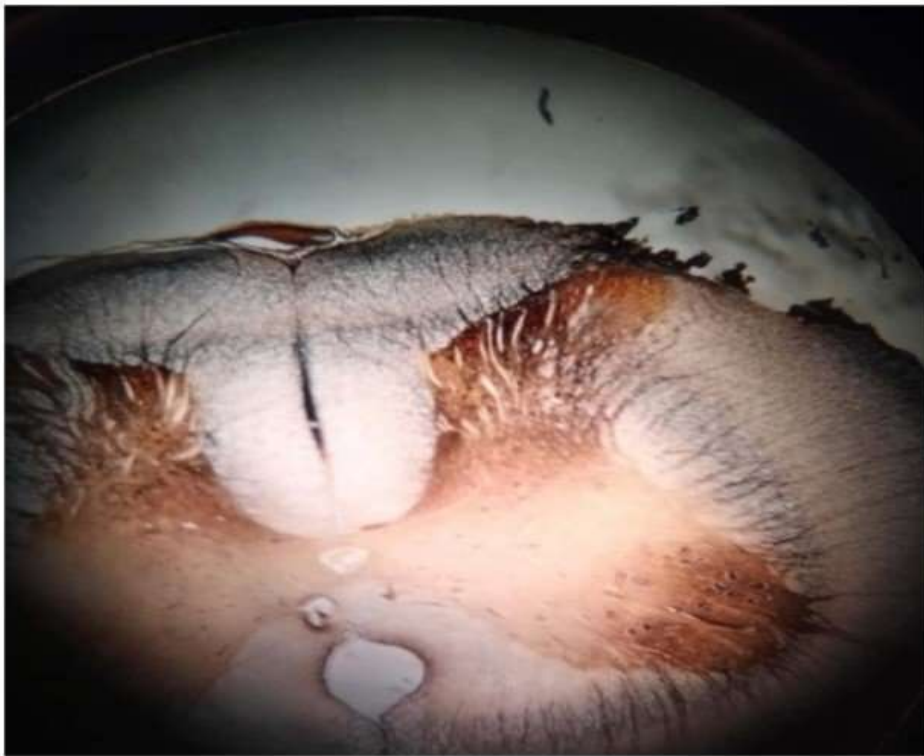

■ طب تعالى بقى نشوف الرسمة :

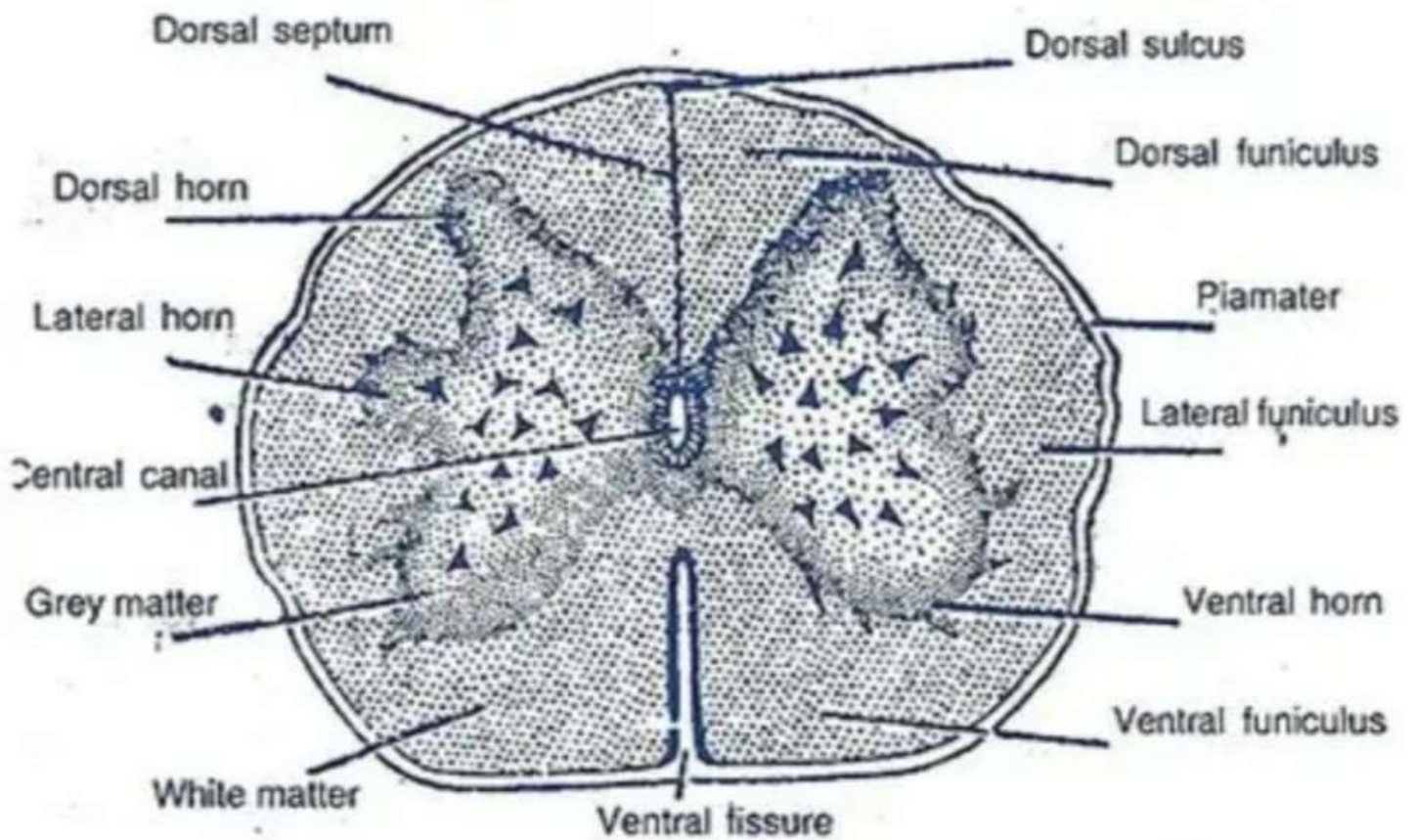

☆ Blood vessels:

• T.s of Vein and artery :



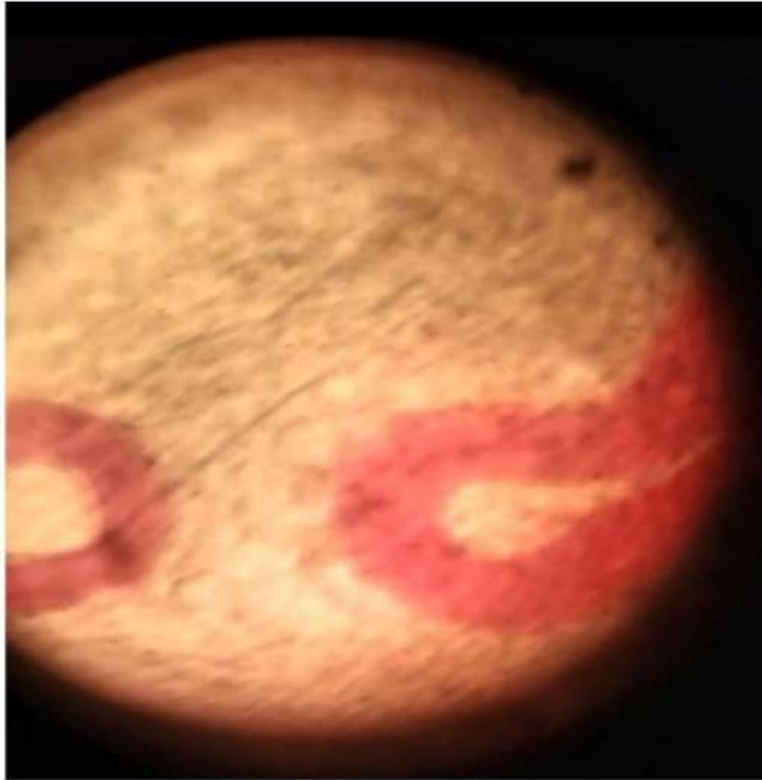

■ طب تعالى بقى نشوف الرسمة :

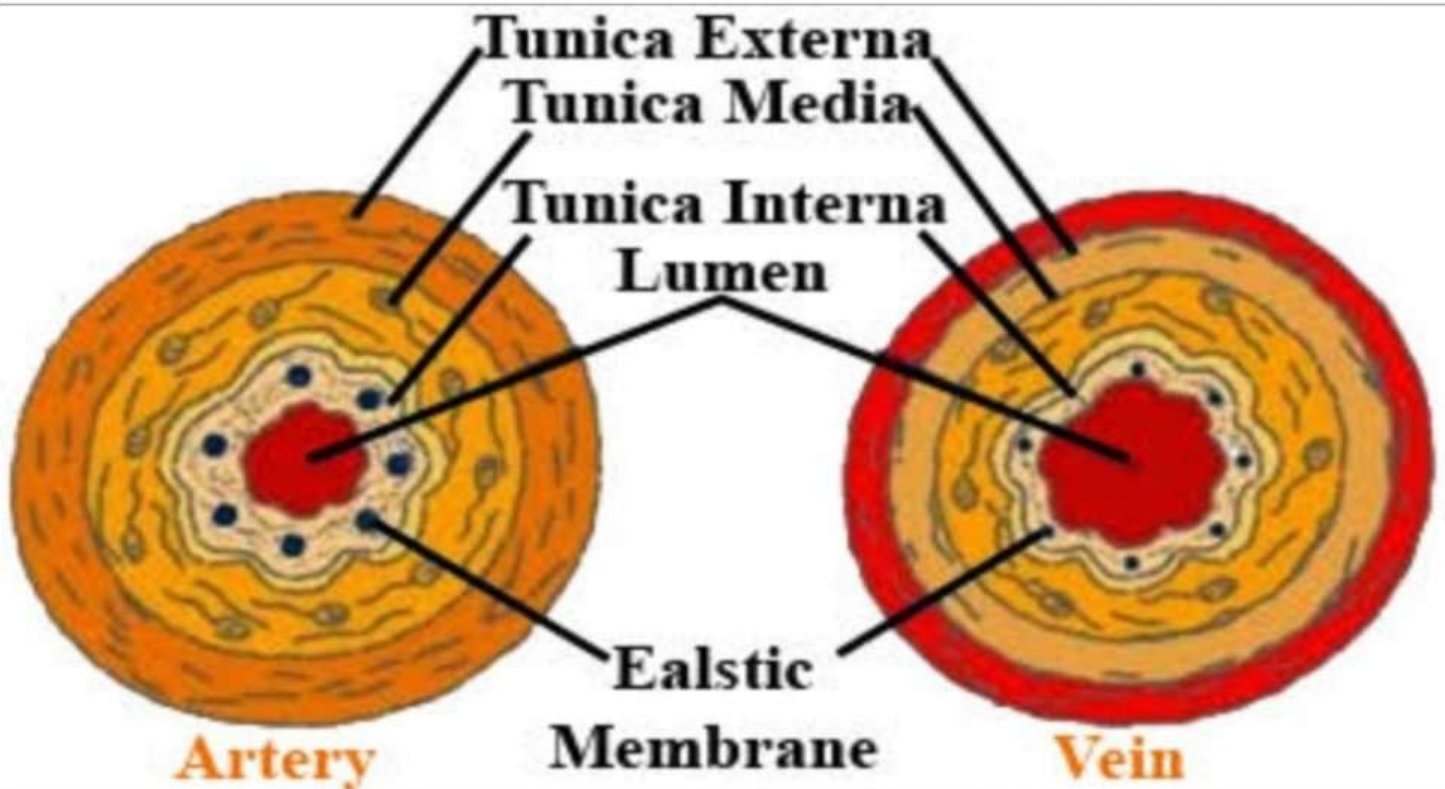

☆ Digestive system:

● T.s of the ileum of the Rabbit :



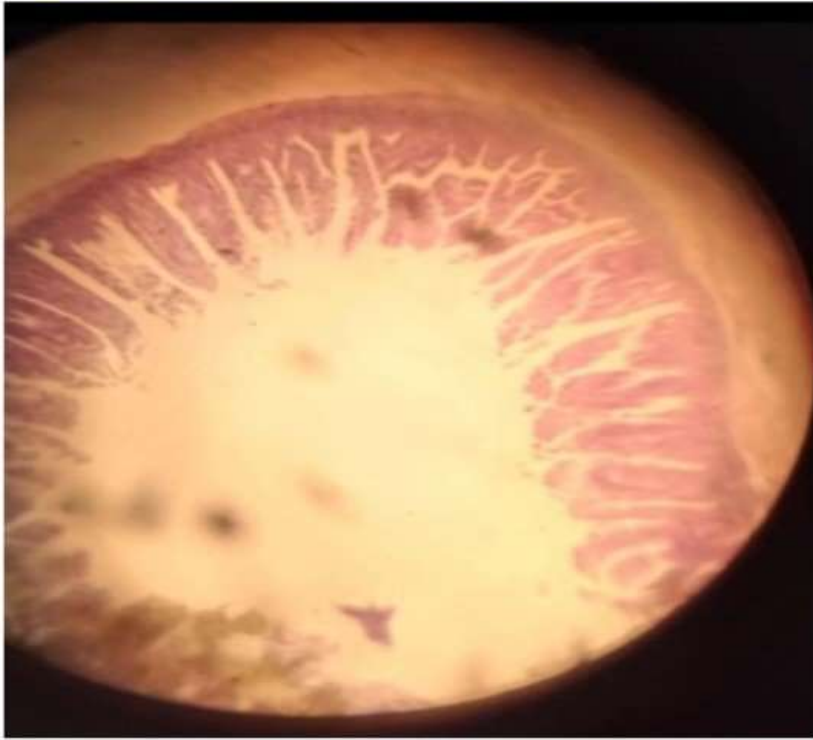

■ طب تعالى بقى نشوف الرسمة :



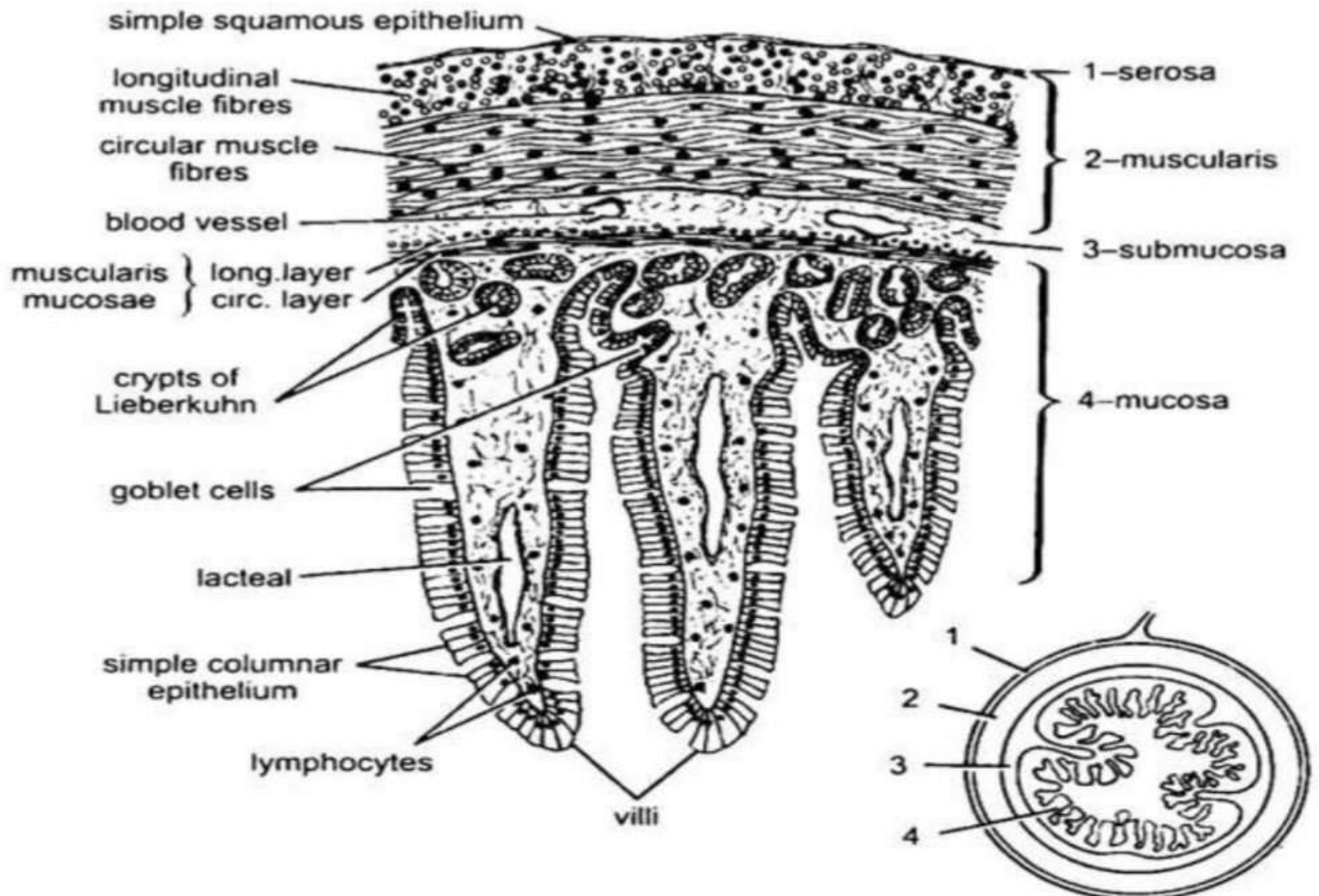

• T.s of the stomach of Rabbit :



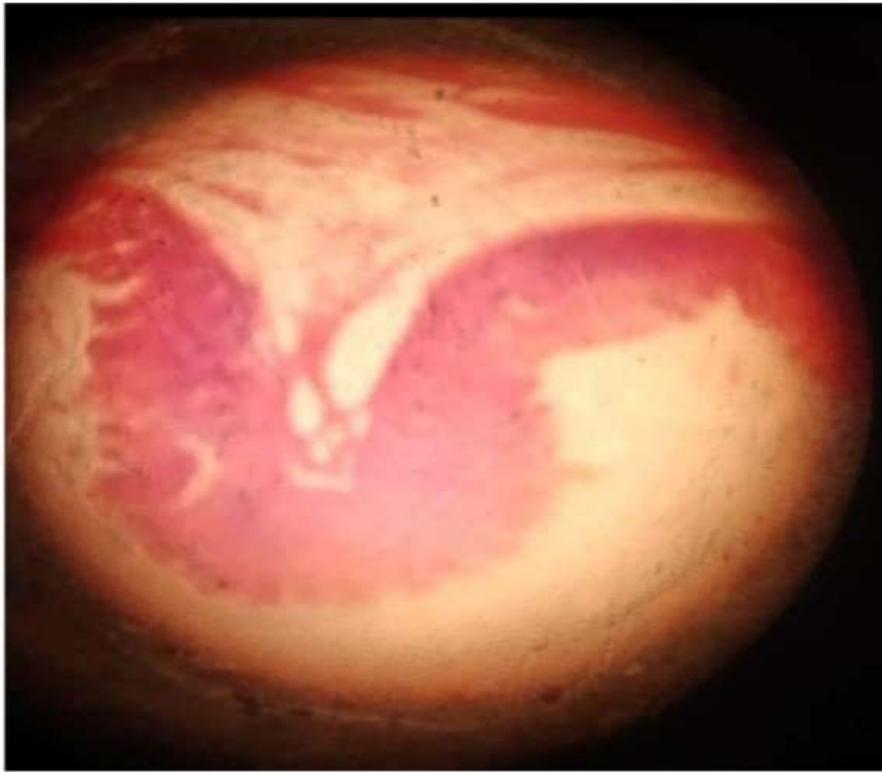

■ طب تعالى بقى نشوف الرسمة :



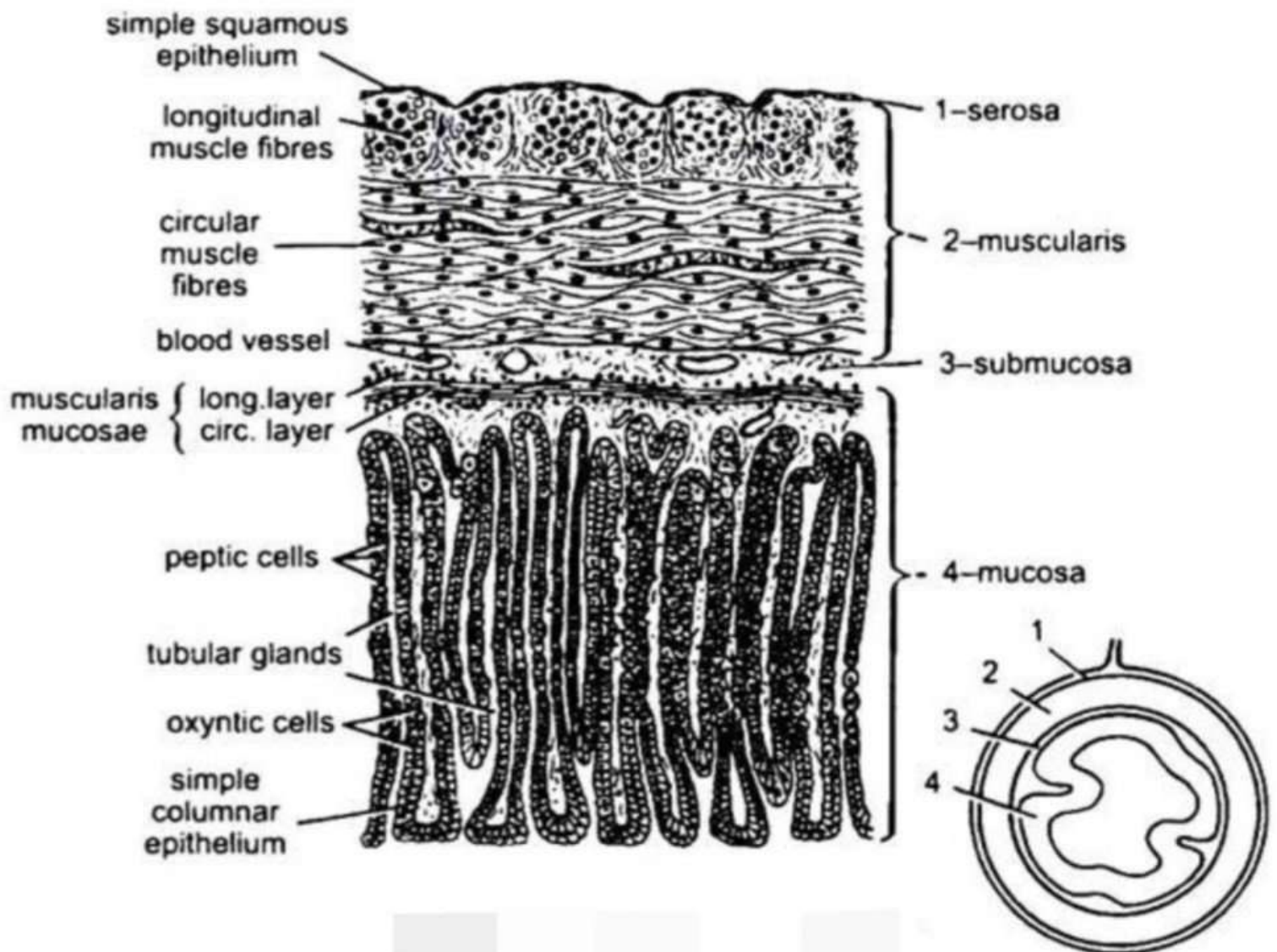

• T.s of the Oesophagus of Rabbit :



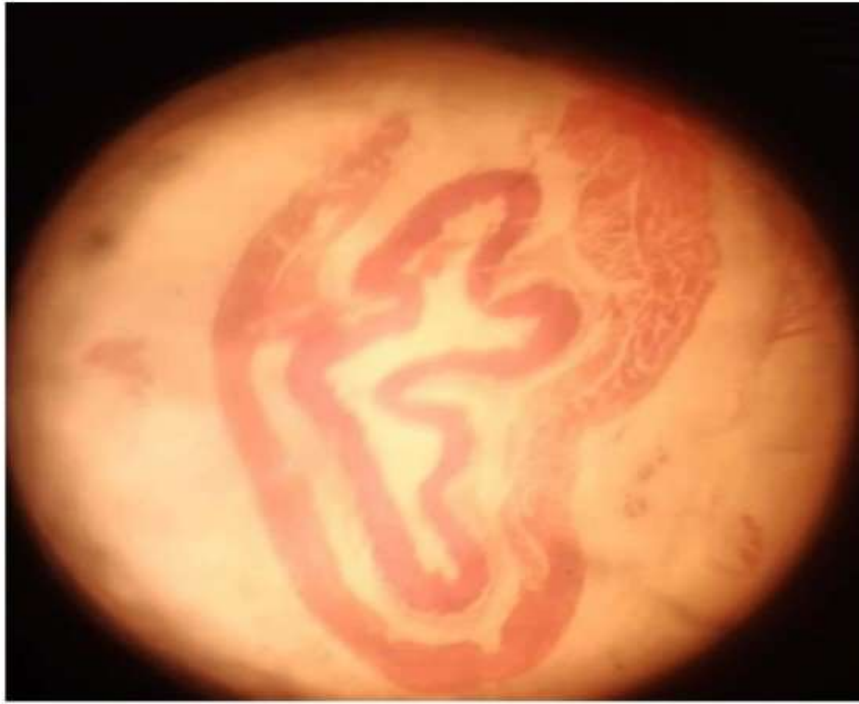

■ طب تعالى بقى نشوف الرسمة :

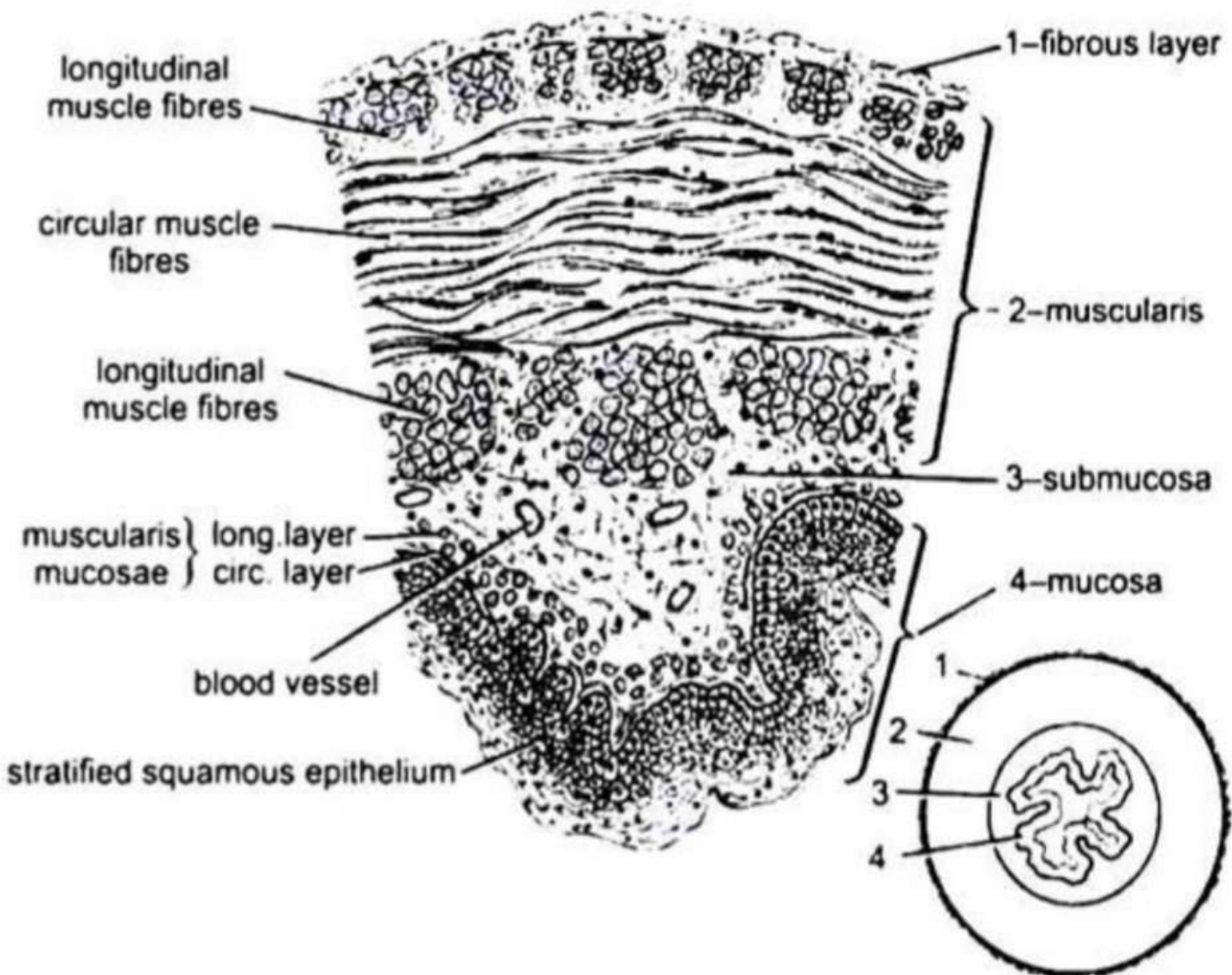

• T.s of the kidney of Rabbit :

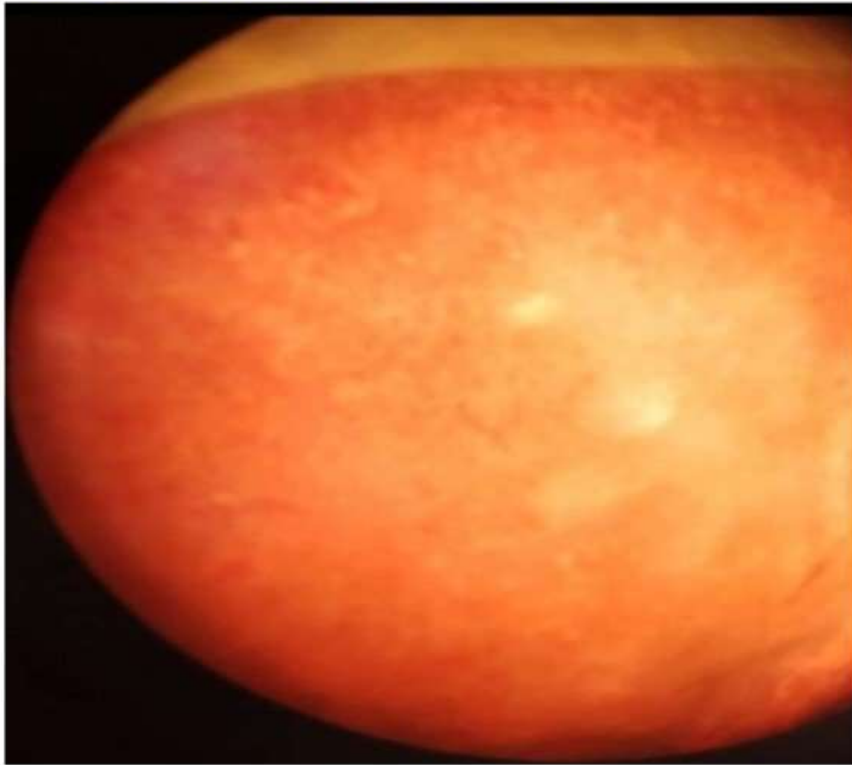

■ طب تعالى بقى نشوف الرسمة :

Ahmed Salah 🌟



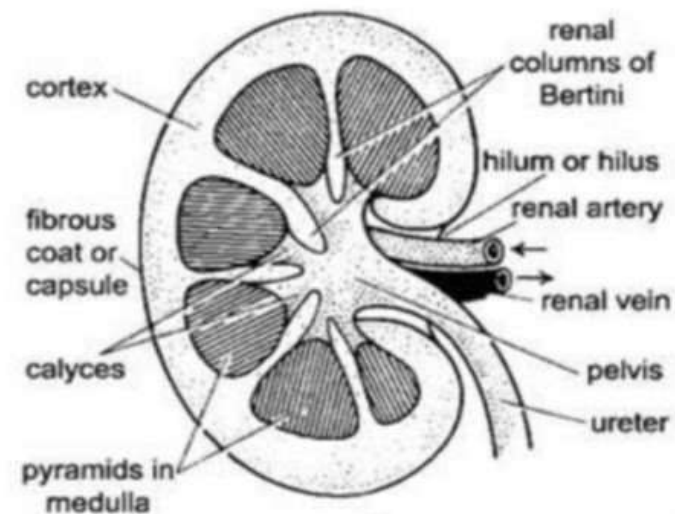

A

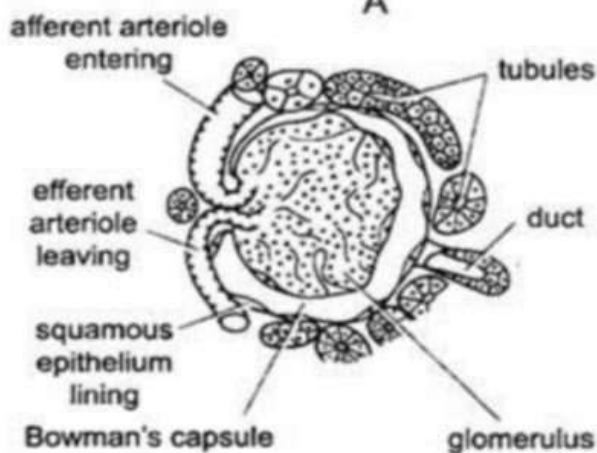

C

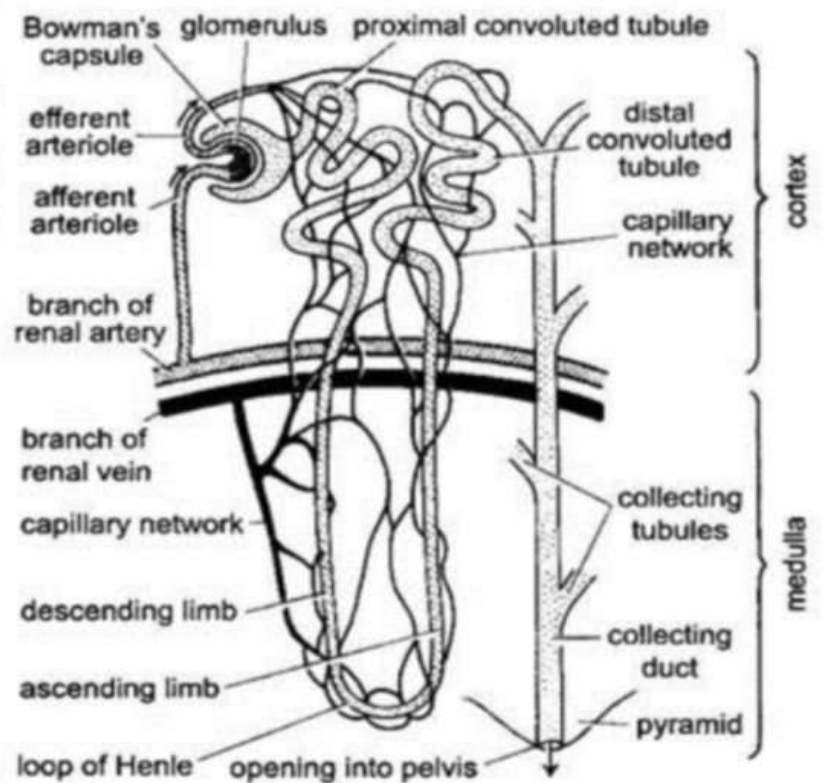

B

• Section of liver of the Pig :



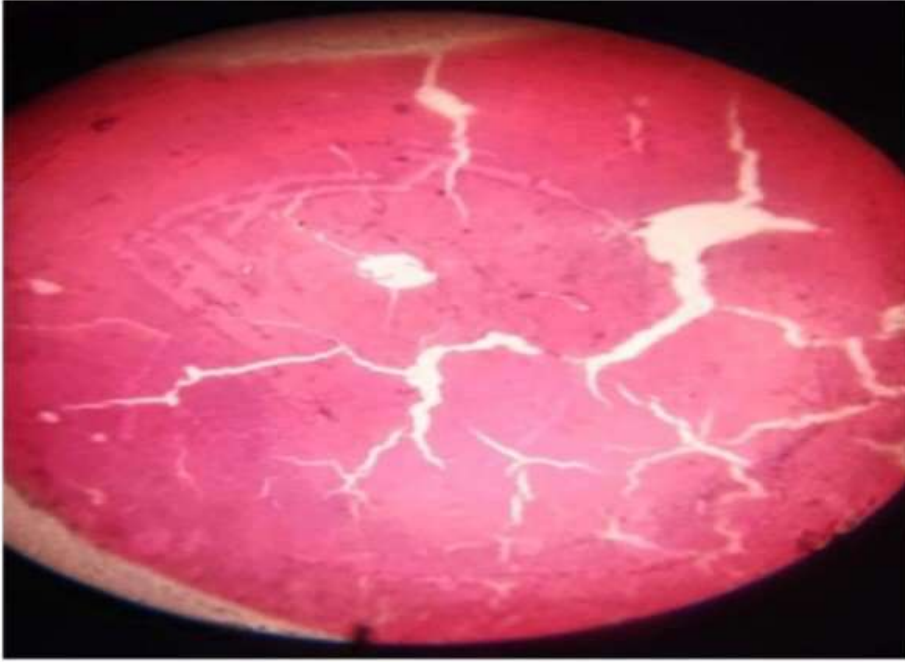

■ طب تعالى بقى نشوف الرسمة :



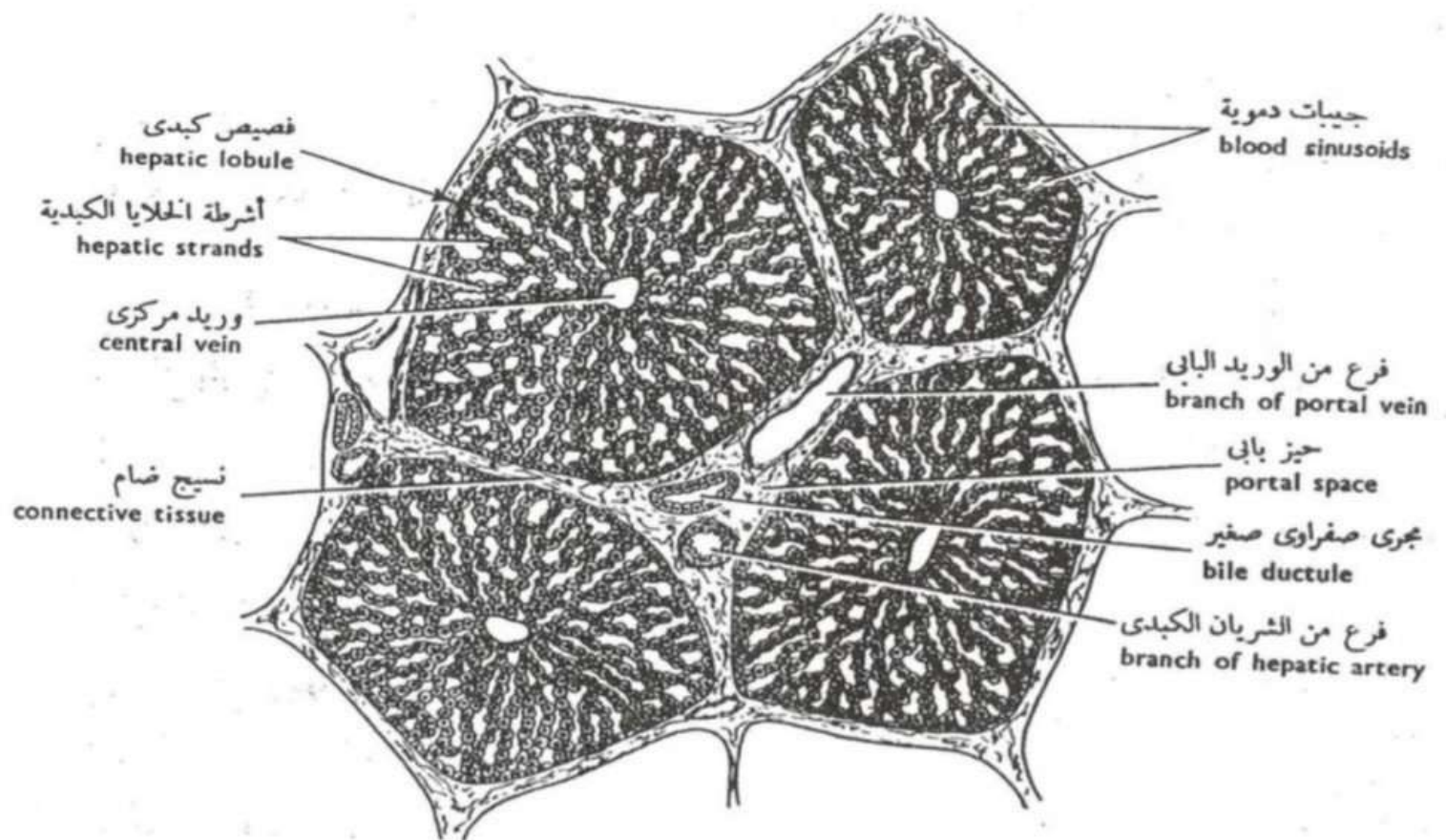

• T.s of testis of Rat :



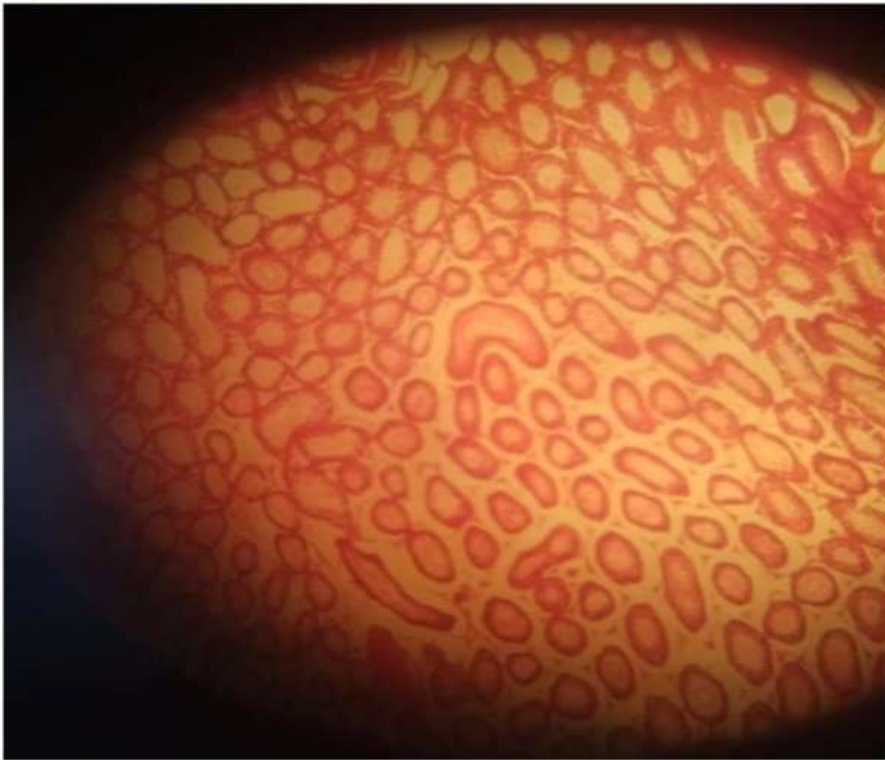

■ طب تعالى بقى نشوف الرسمة :



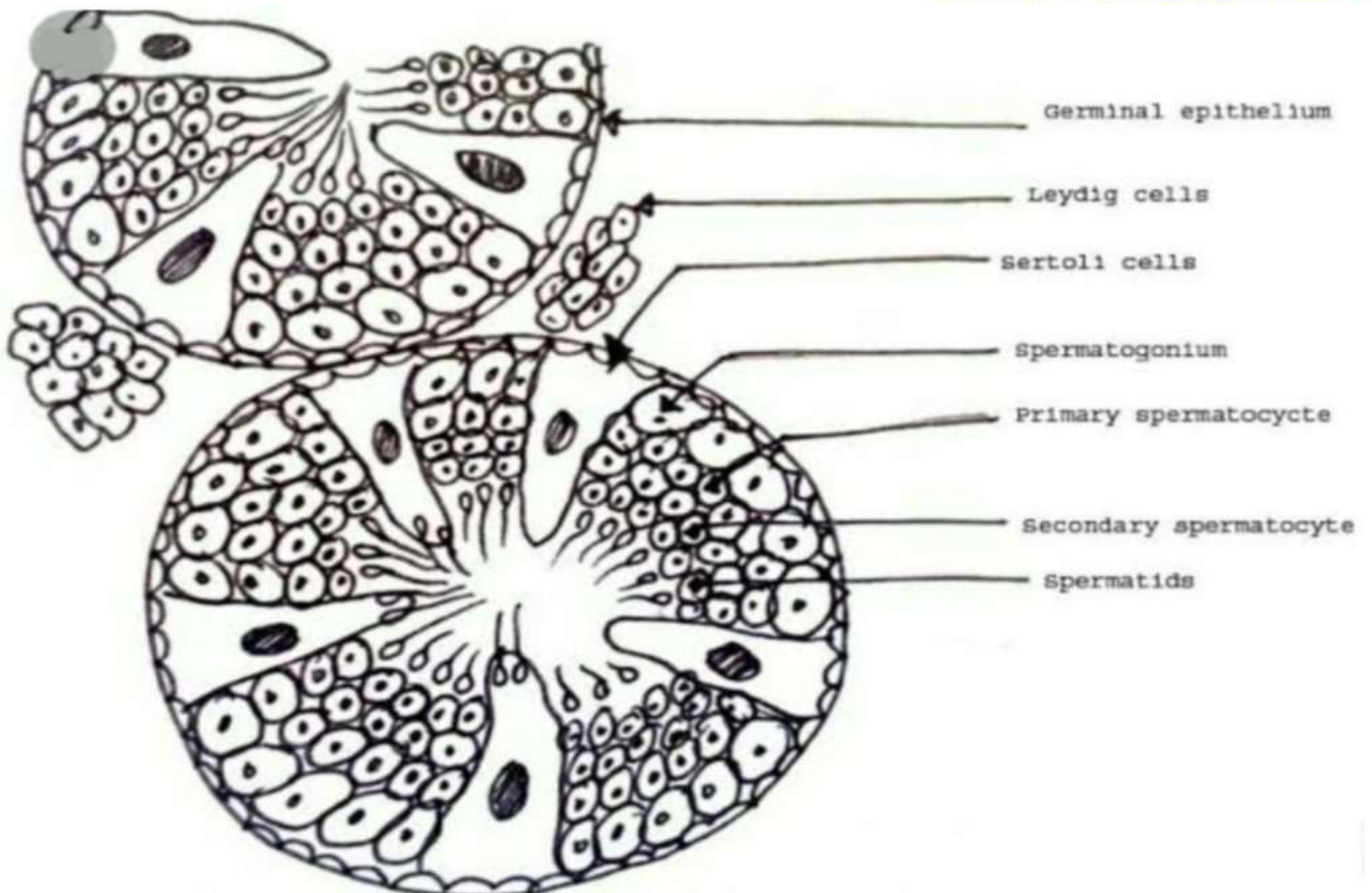

- T.s of Ovary of Cat :



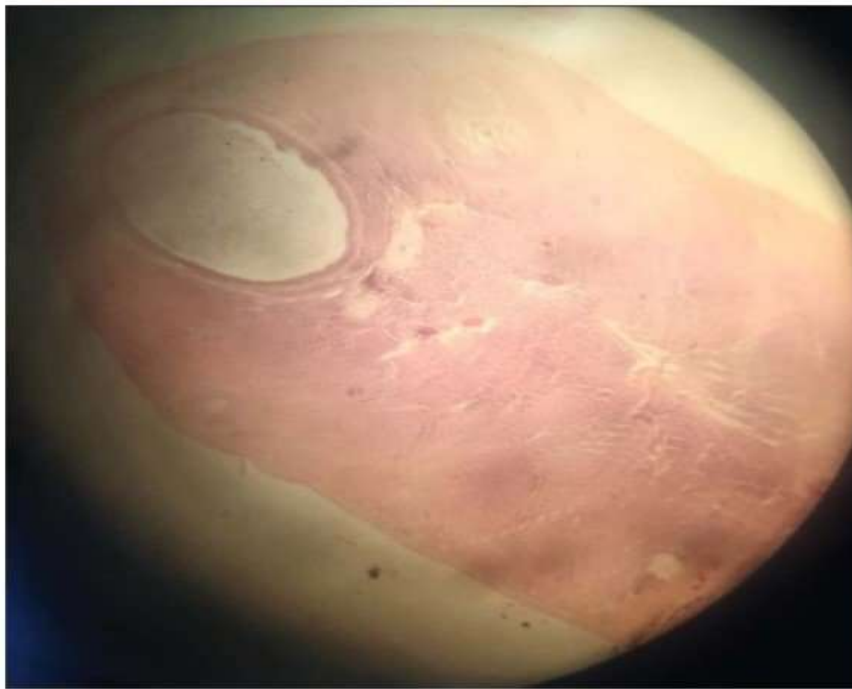

■ طب تعالى بقى نشوف الرسمة :



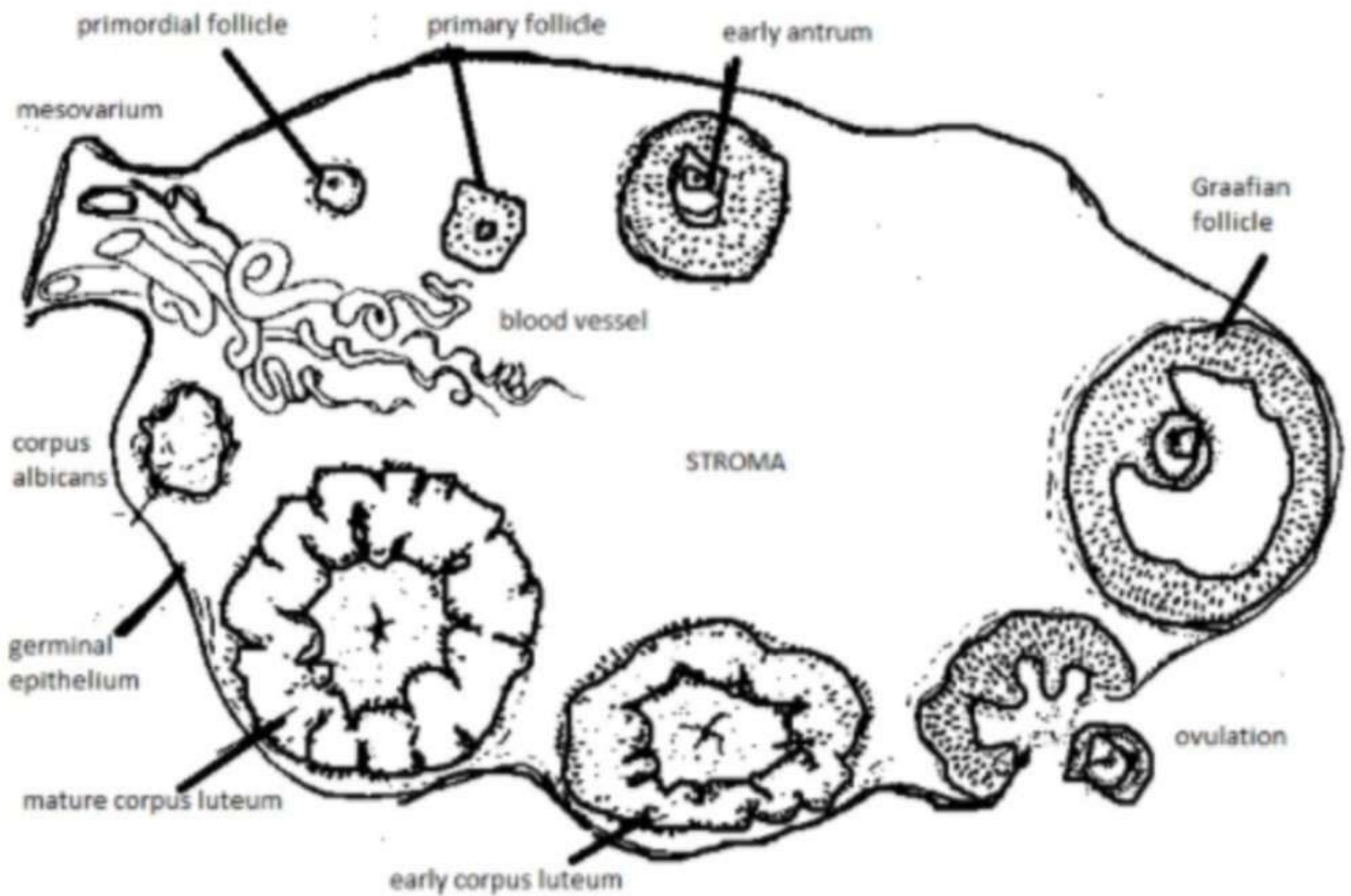

thank you



By : Ahmed Salah ✨

♥ وفقكم الله إن شاء الله يا علماء المستقبل